Электронные микрофотографии

к VII коллоквиуму

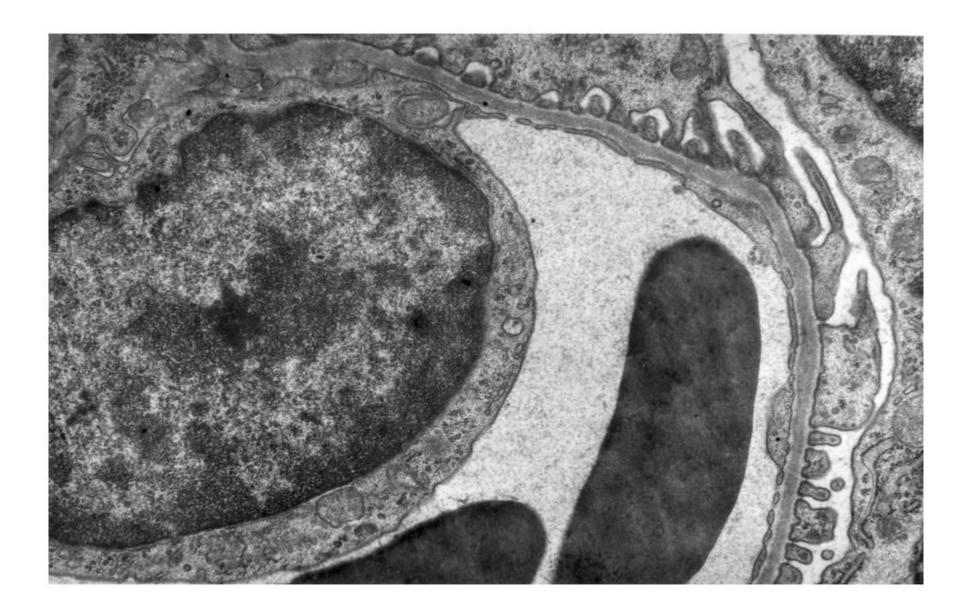

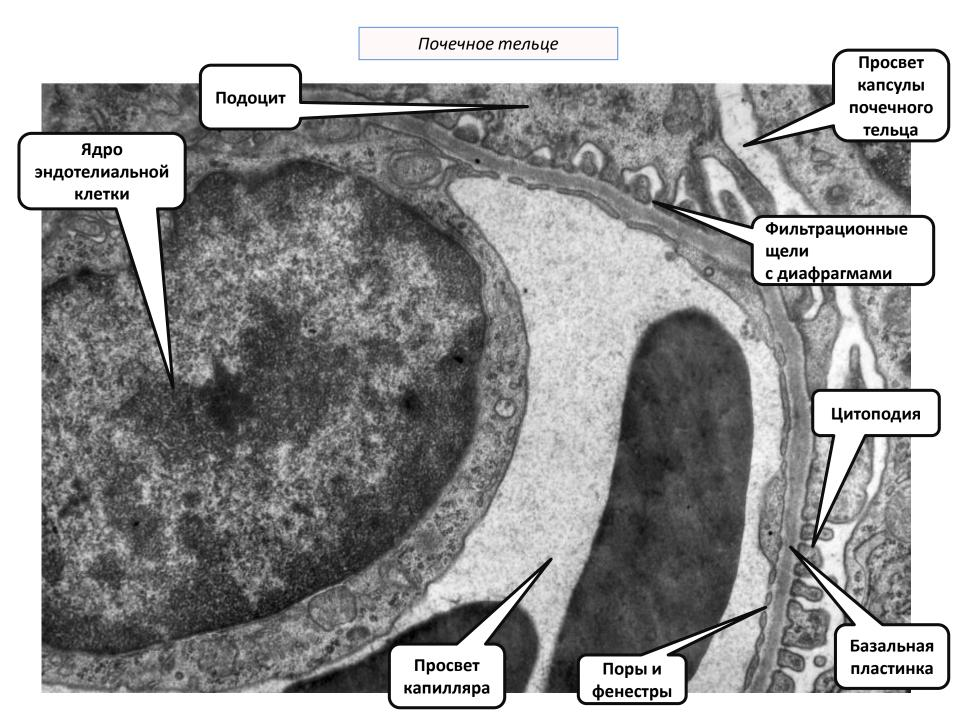

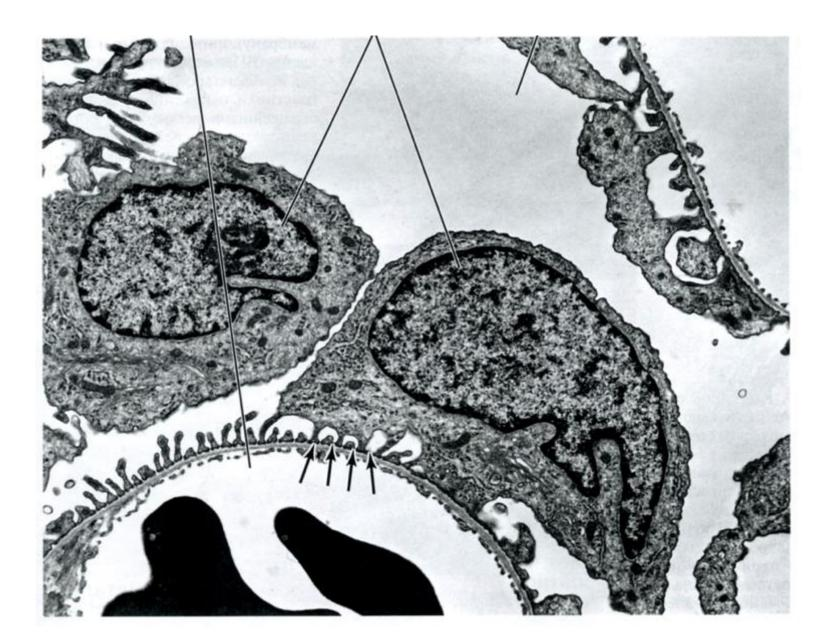

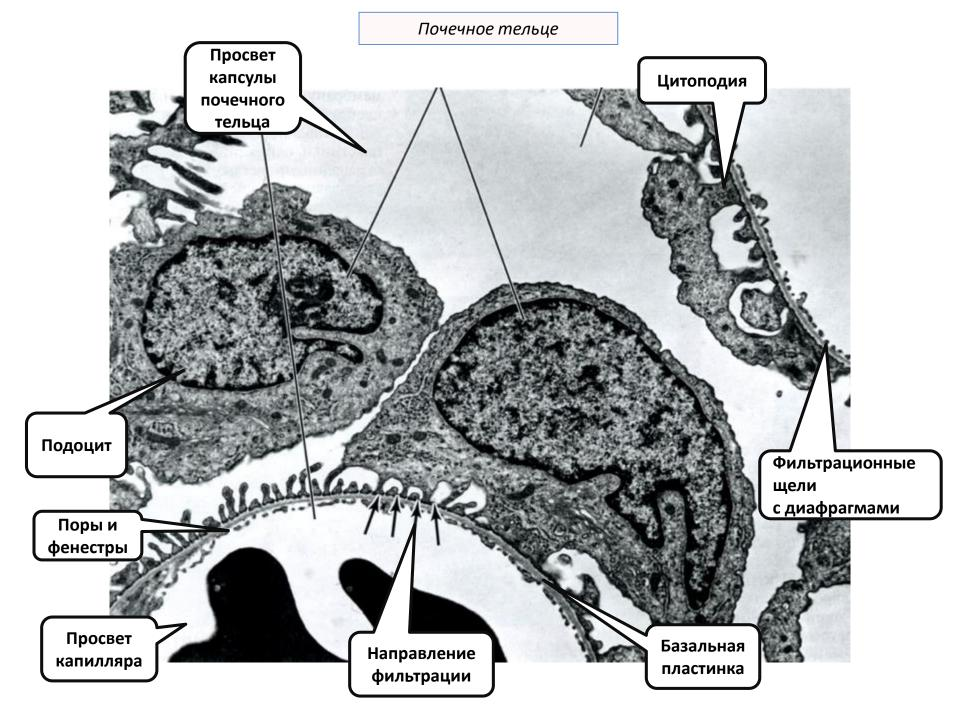

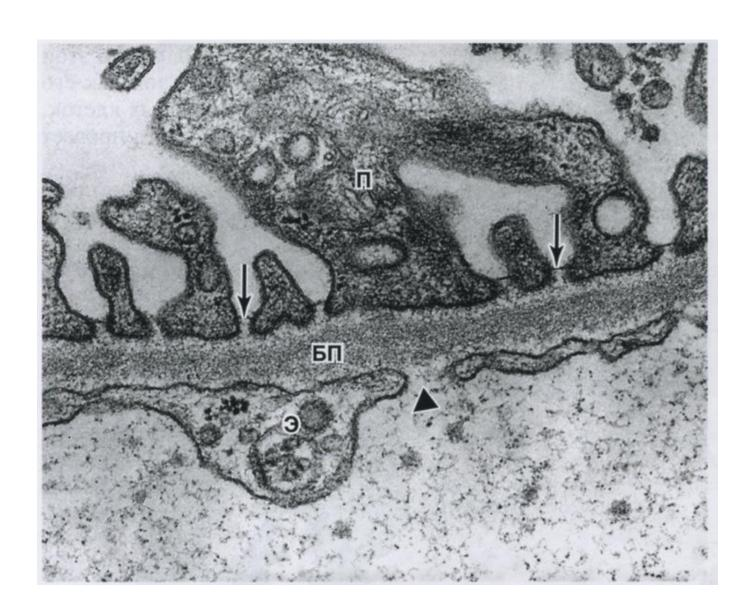

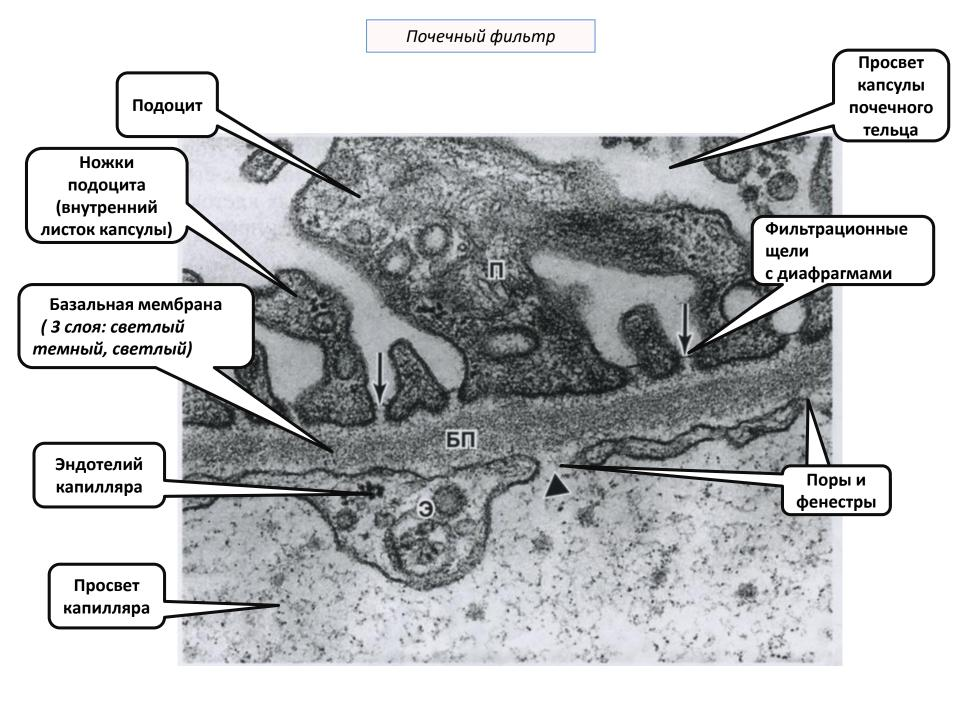

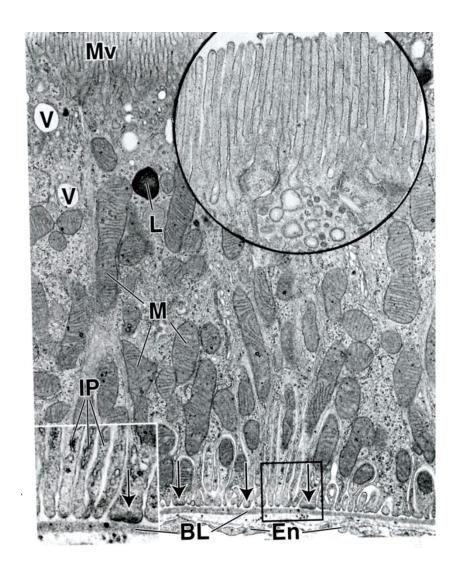

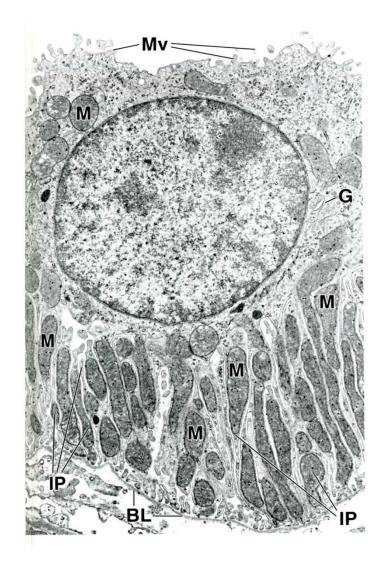

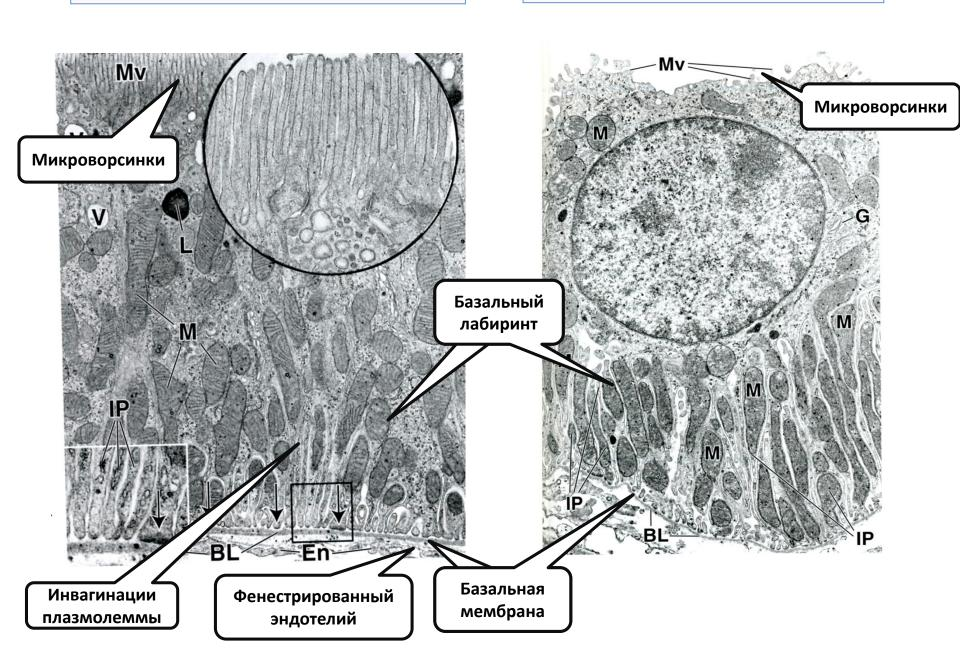

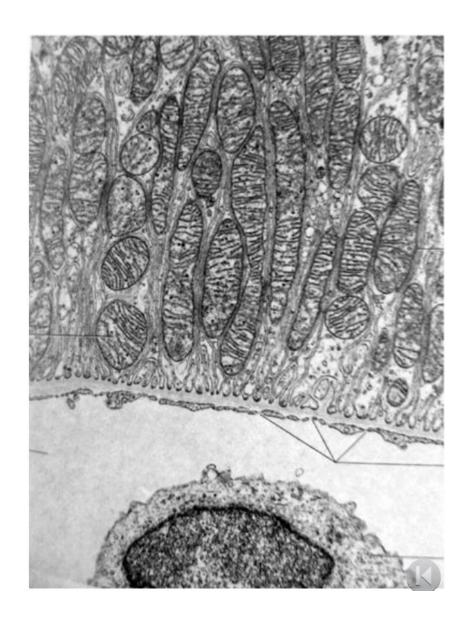

Базальный лабиринт почечного канальца

