ЭНДОКРИННАЯ СИСТЕМА

Препараты

Кафедра гистологии, эмбриологии и цитологии лечебного факультета

- •**№109** Гипофиз человека (окраска по Маллори)
- •**№110** Щитовидная железа в норме (гематоксилин-эозин)
- •**№110**а Щитовидная железа при гипофункции (гематоксилин-эозин)
- •**№111** Паращитовидная железа (гематоксилин-эозин)
- •**№112** Надпочечник (гематоксилин-эозин)
- •**№113** Эпифиз человека (гематоксилин-эозин)

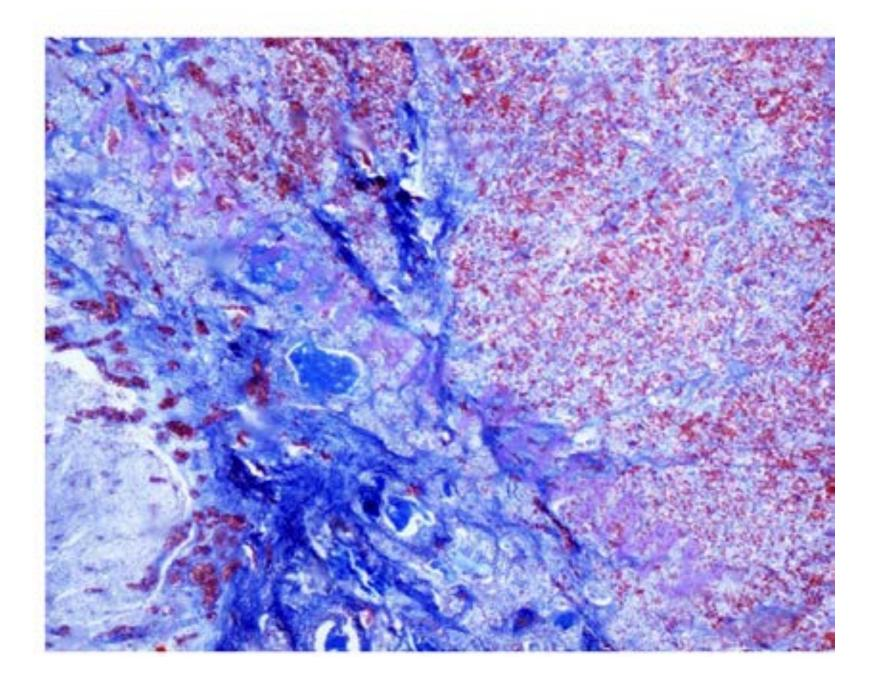

Препарат №109 «Гипофиз человека».



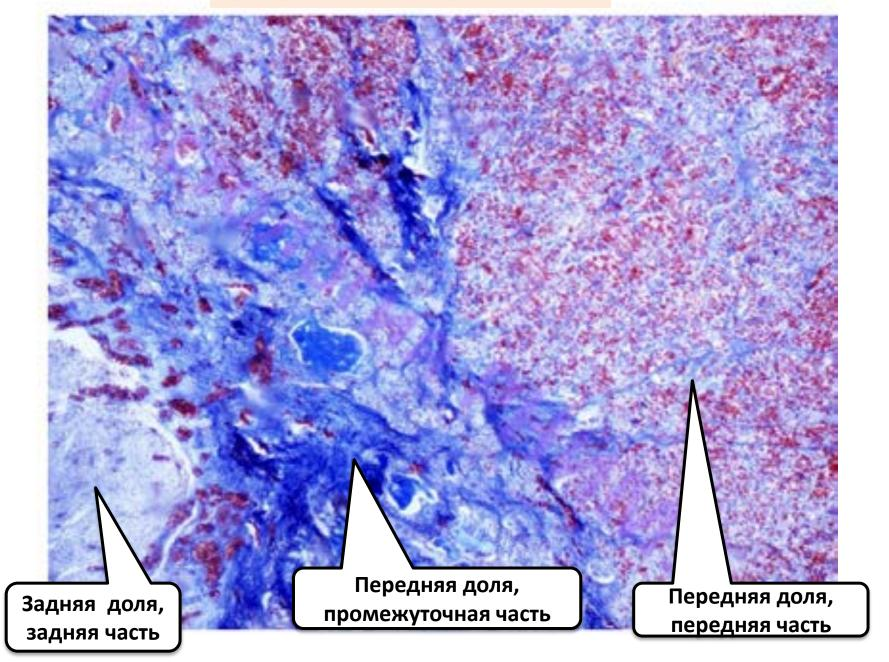

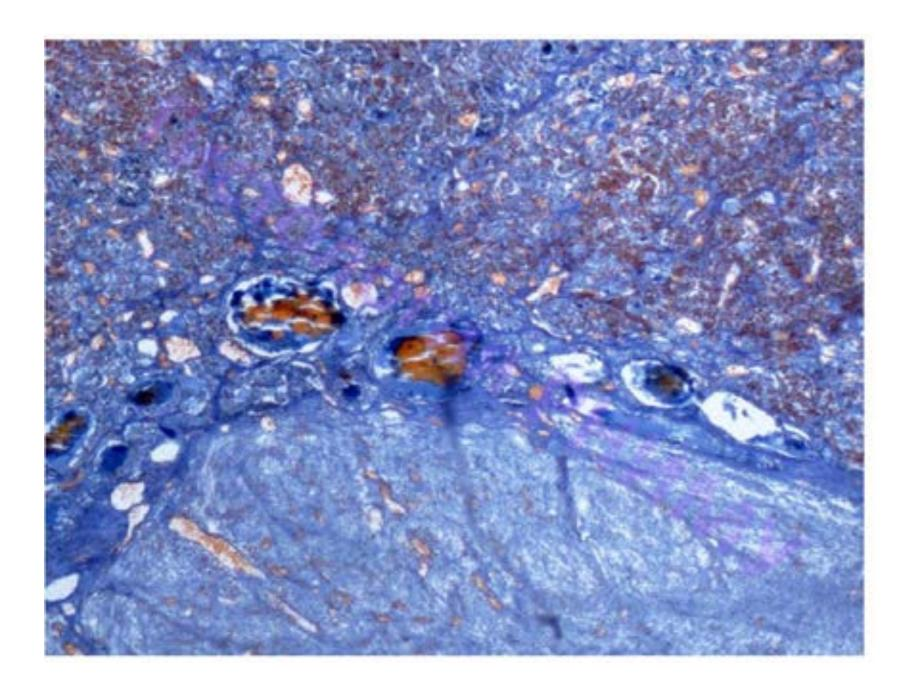

Препарат №109 «Гипофиз человека».

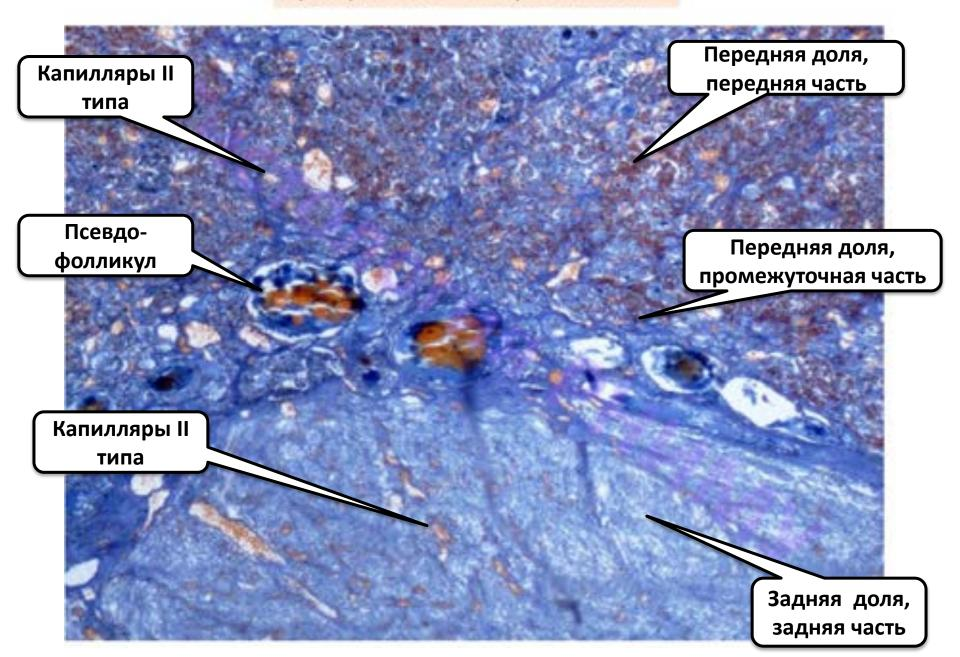

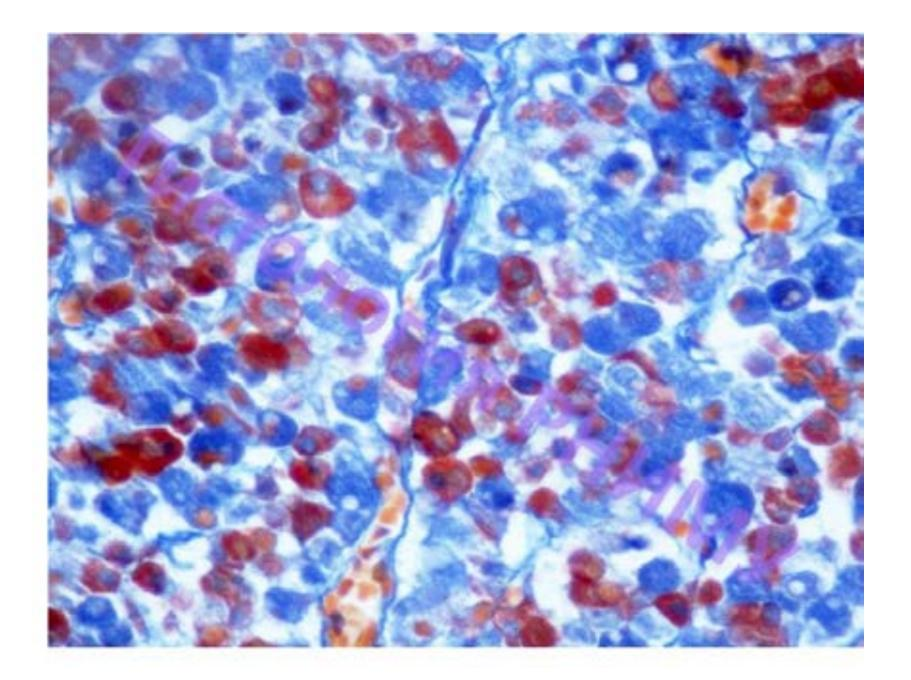

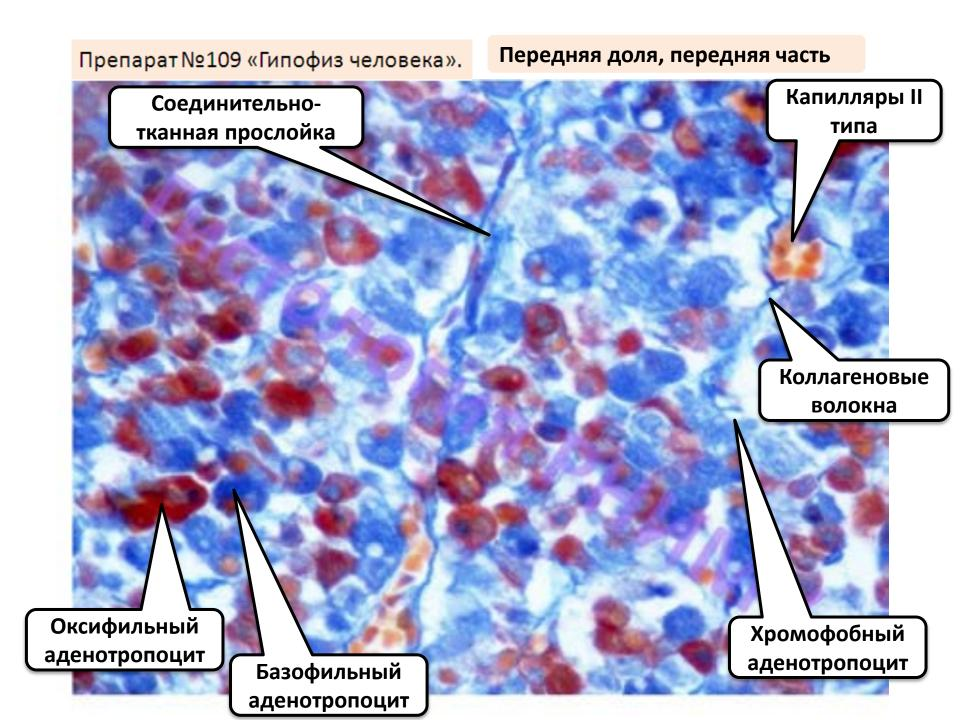

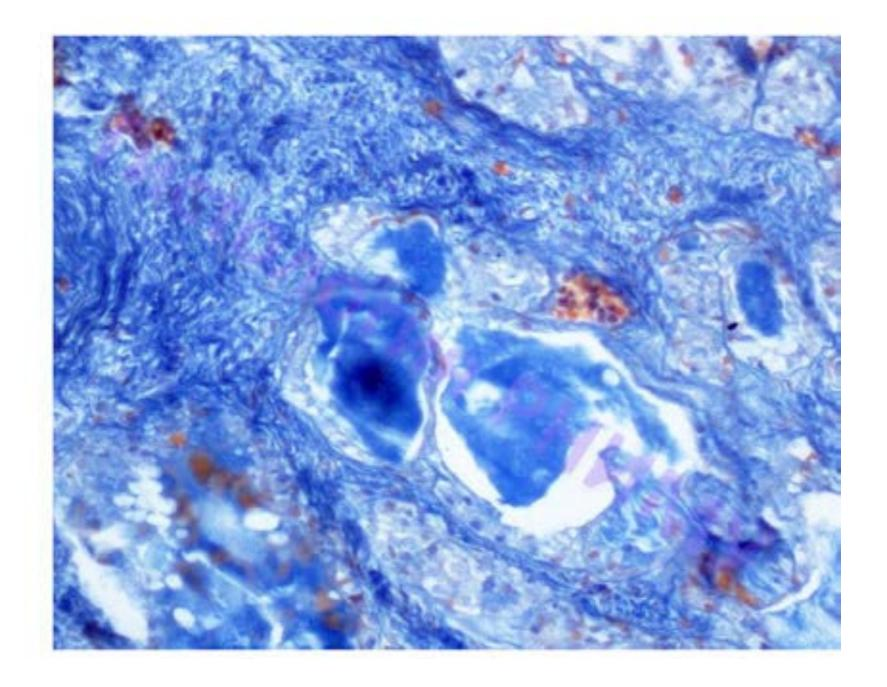

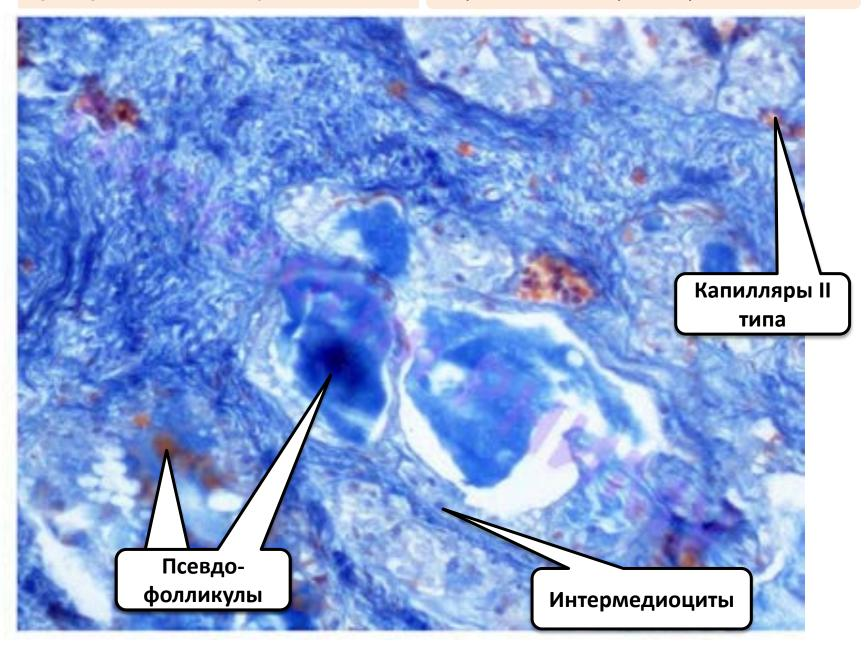

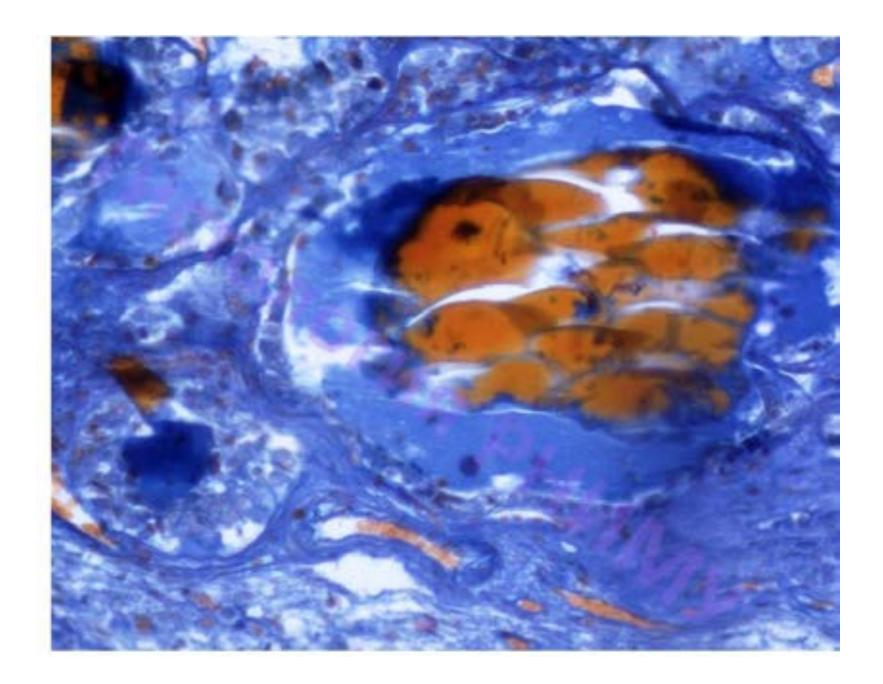

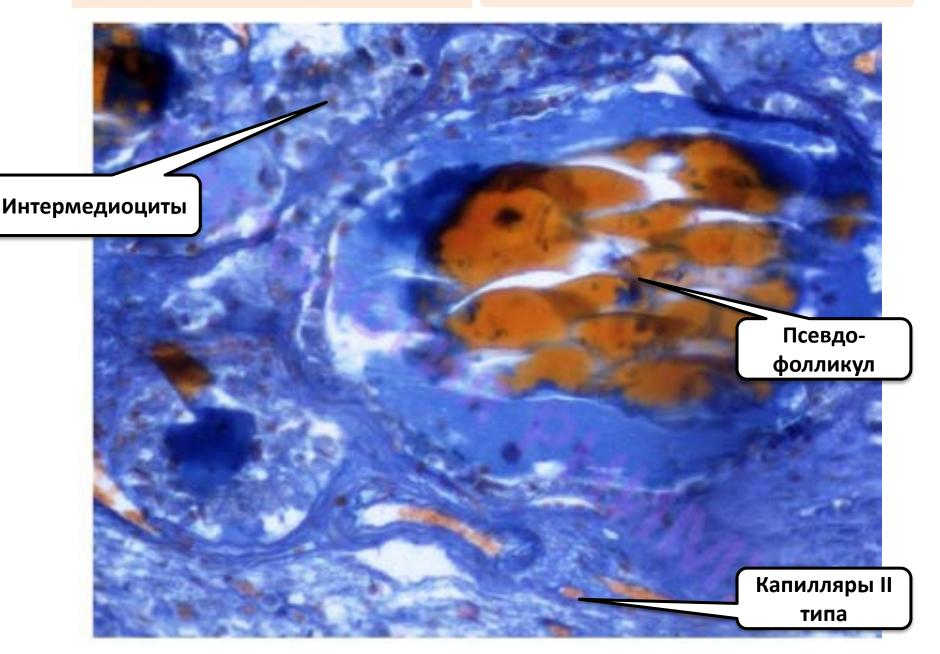

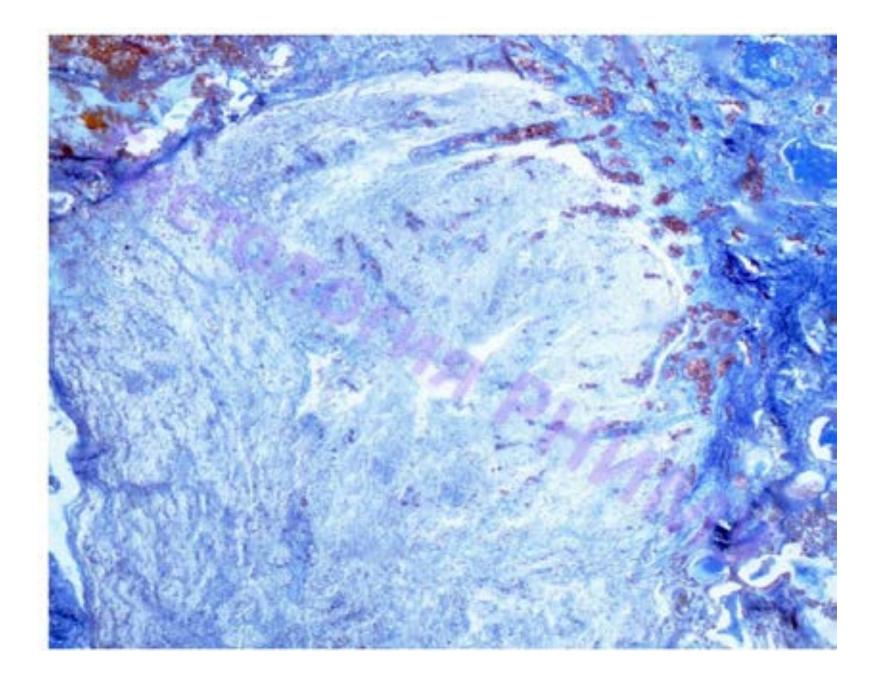

Задняя доля, задняя часть Передняя доля, промежуточная часть

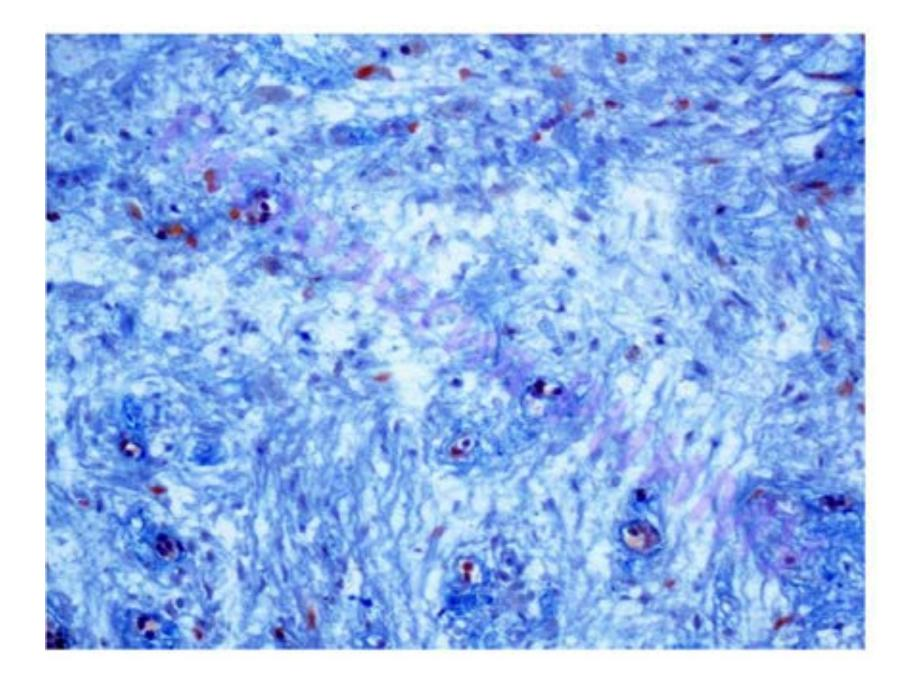

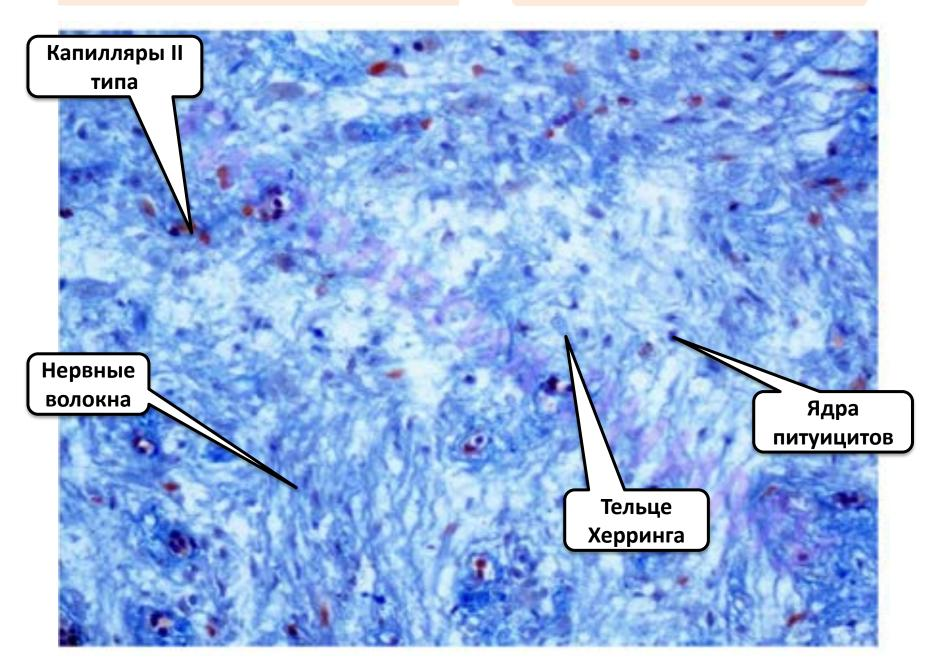

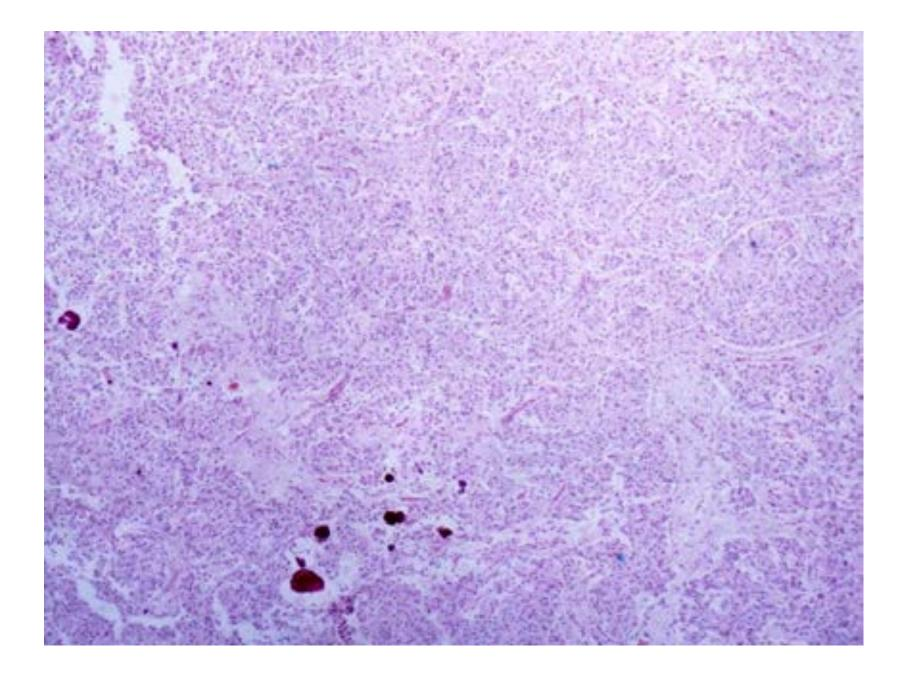

Препарат №113 «Эпифиз»

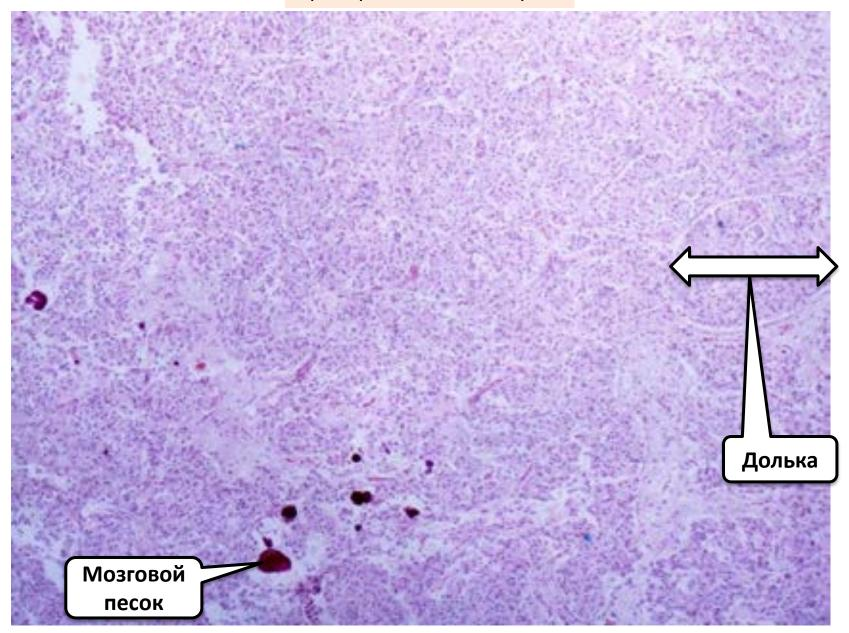

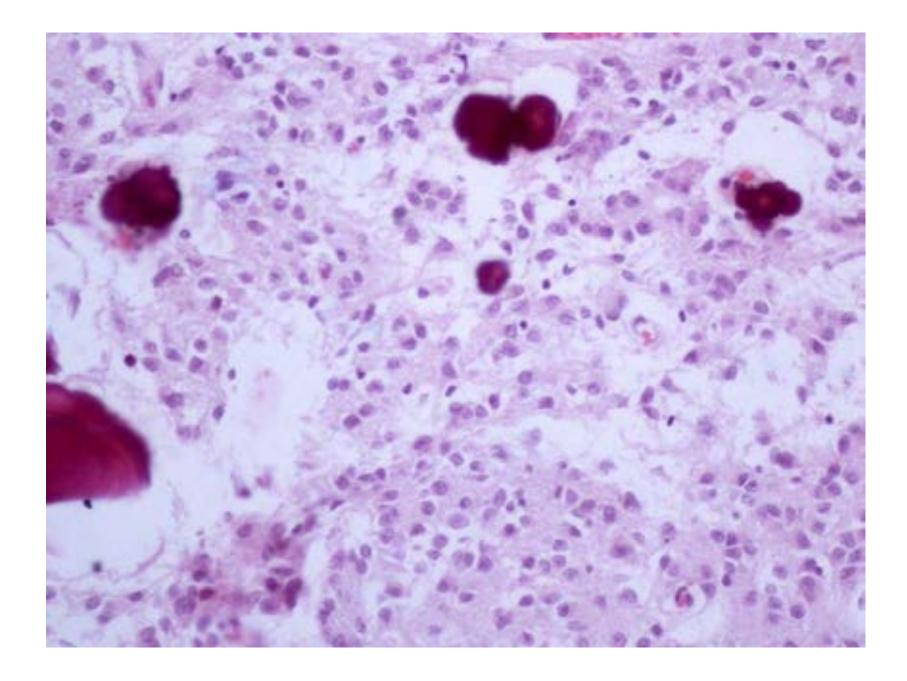

Препарат №113 «Эпифиз»

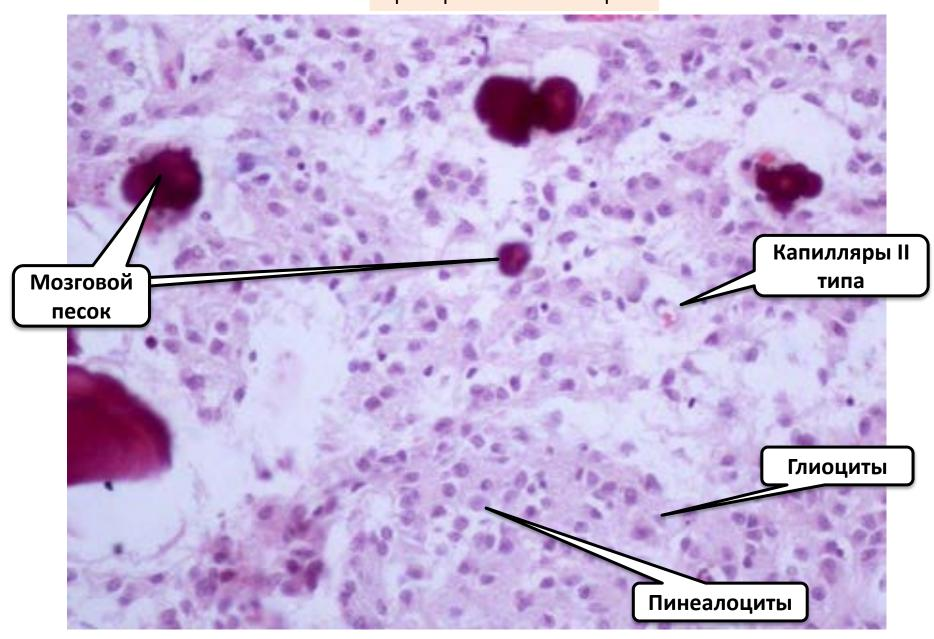

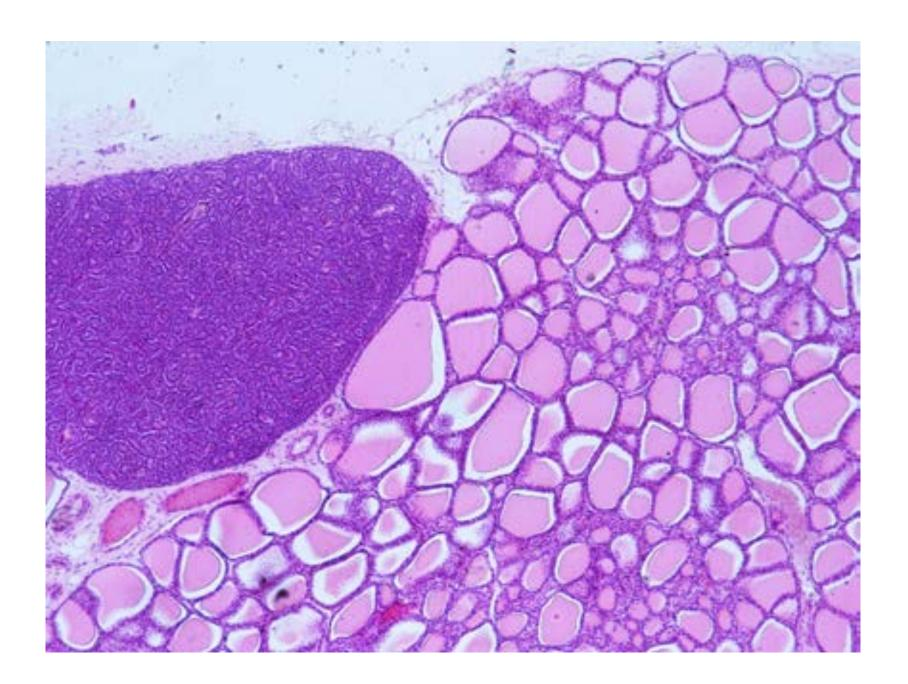

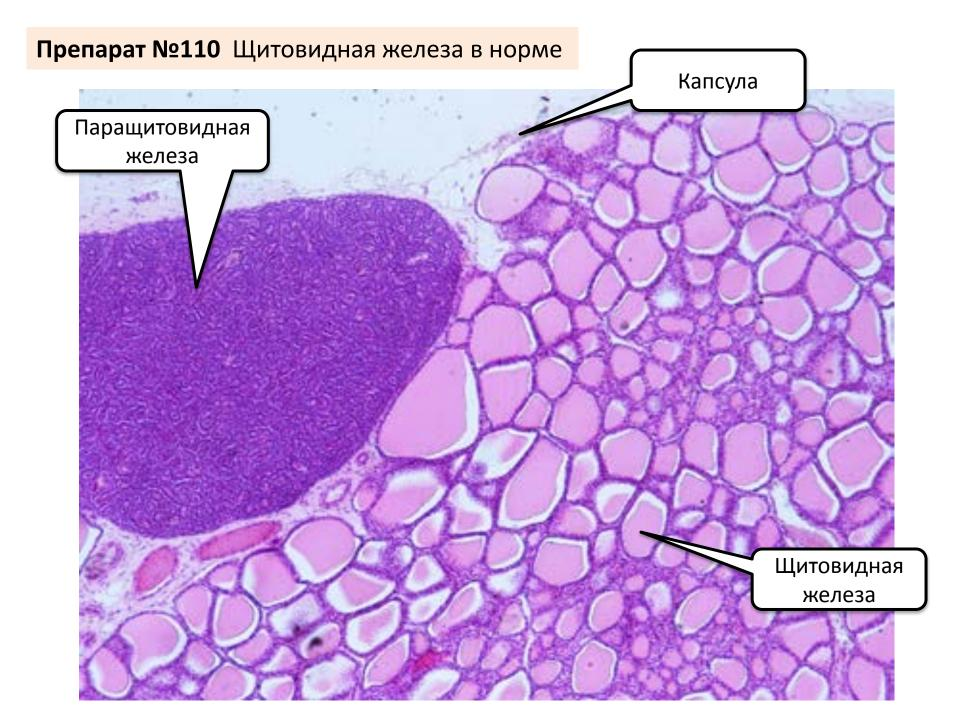

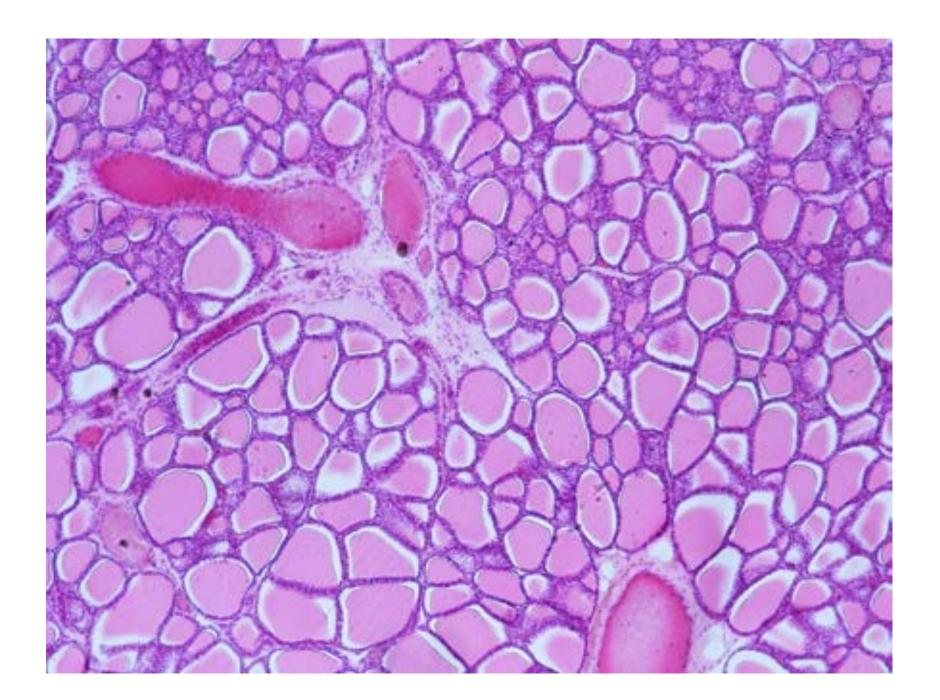

Препарат №110 Щитовидная железа в норме

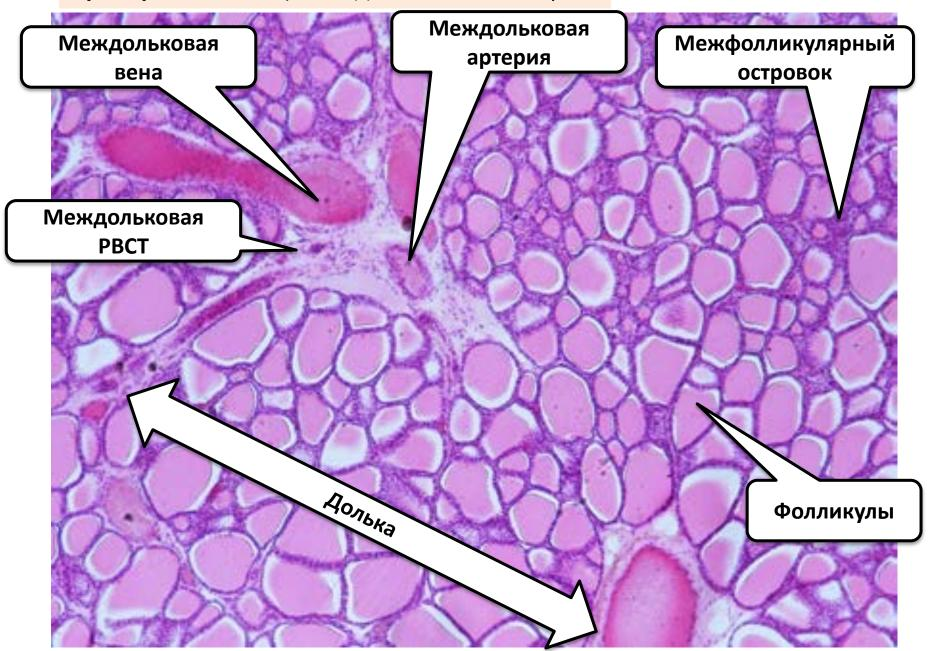

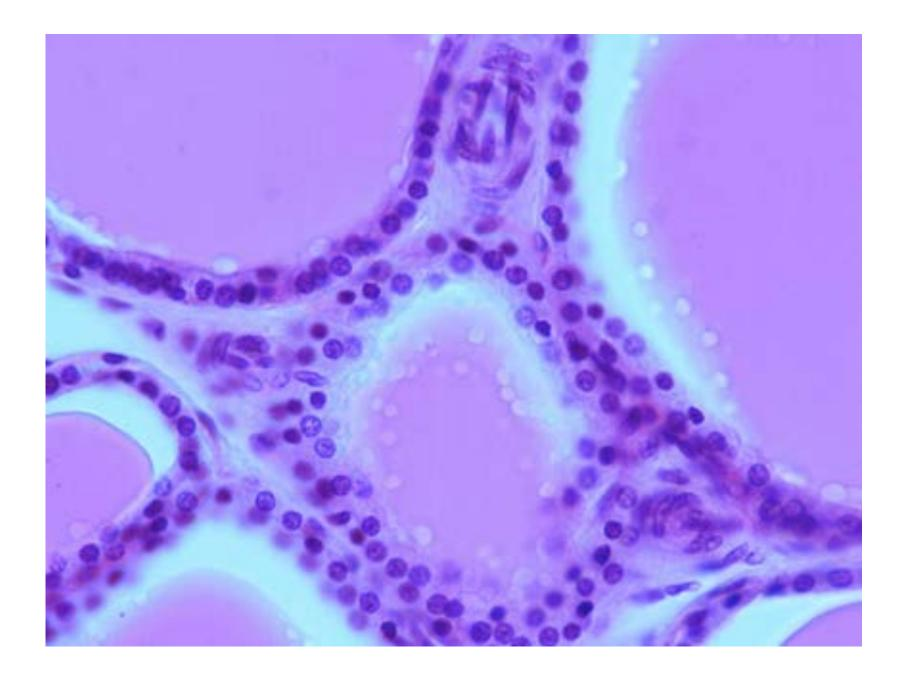

Препарат №110 Щитовидная железа в норме

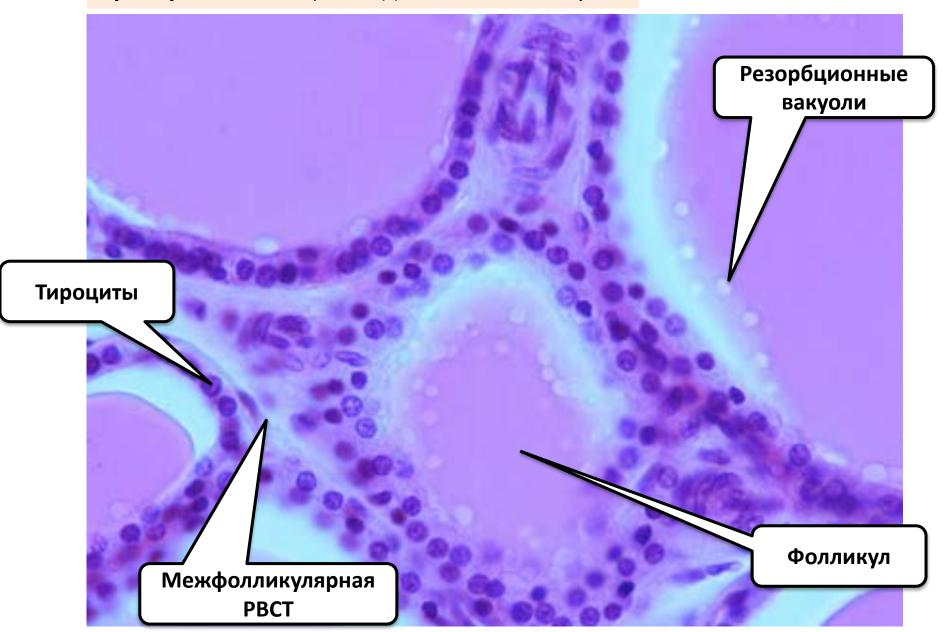

Препарат №110a «Щитовидная железа при гипофункции»

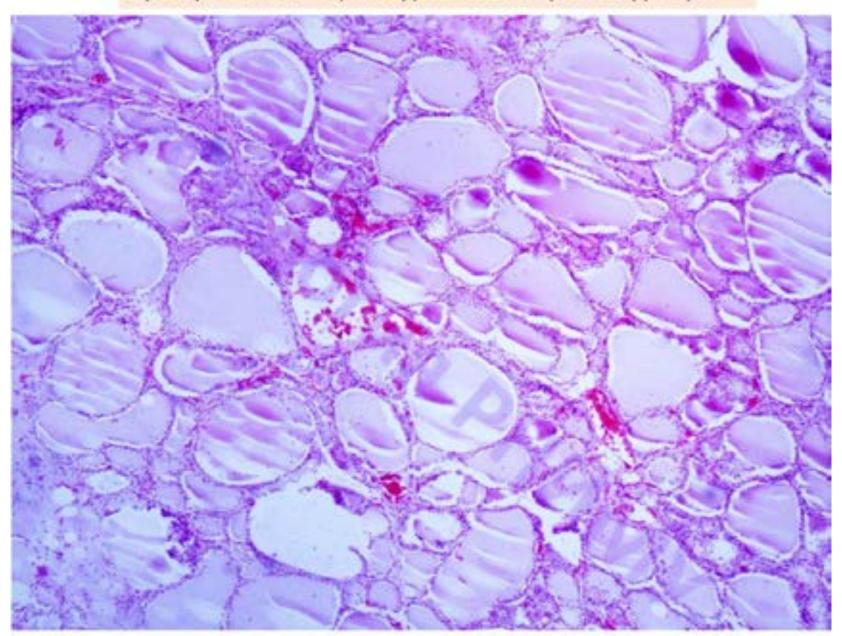

Препарат №110a «Щитовидная железа при гипофункции»

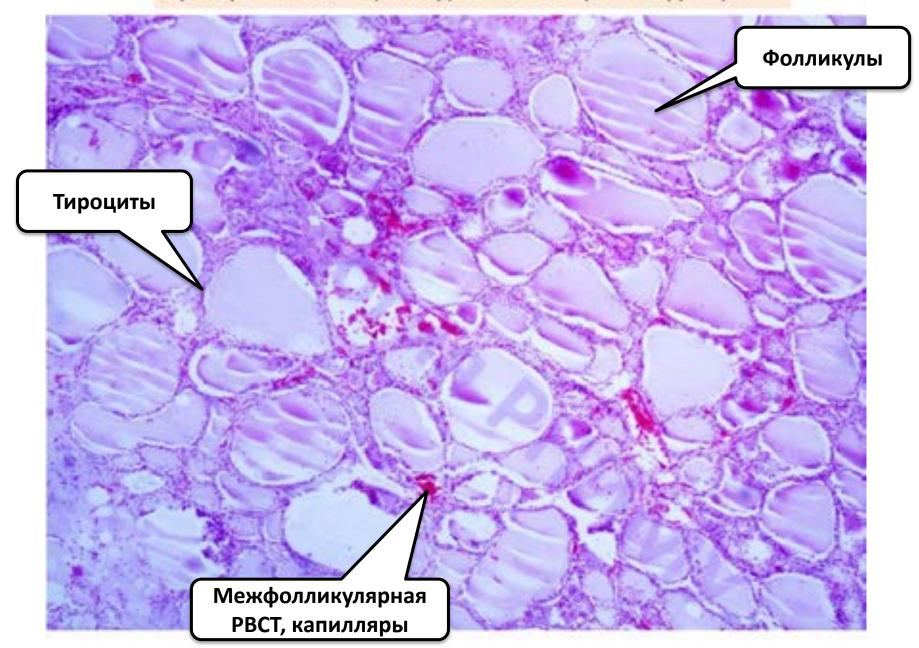

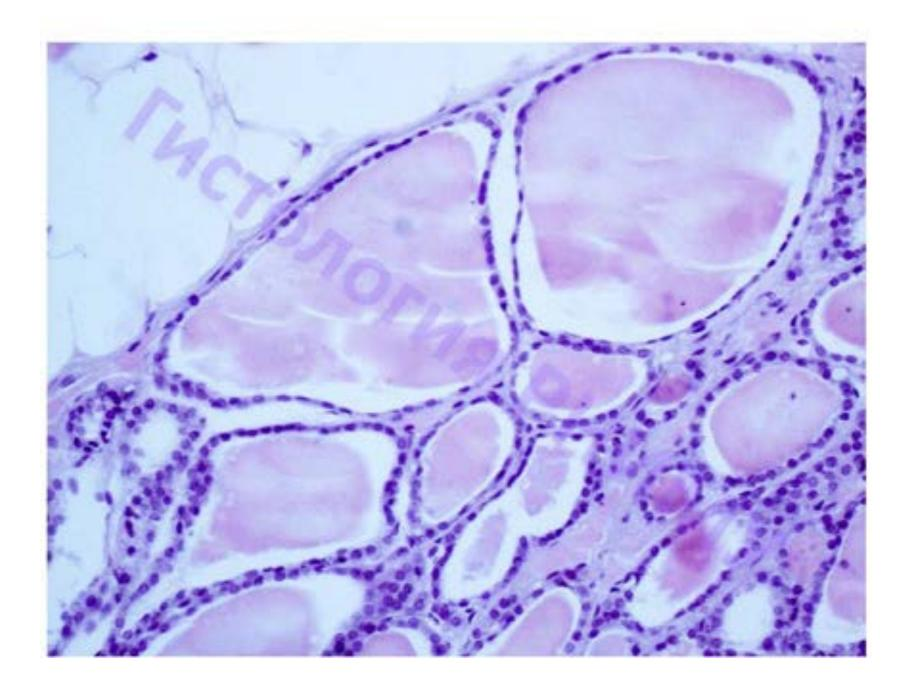

Препарат №110a «Щитовидная железа при гипофункции»

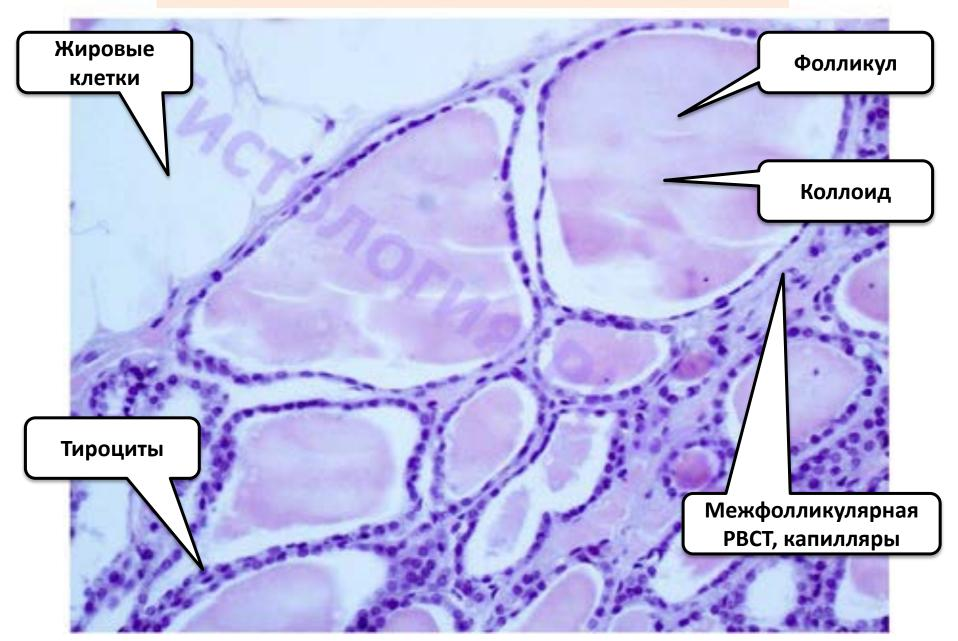

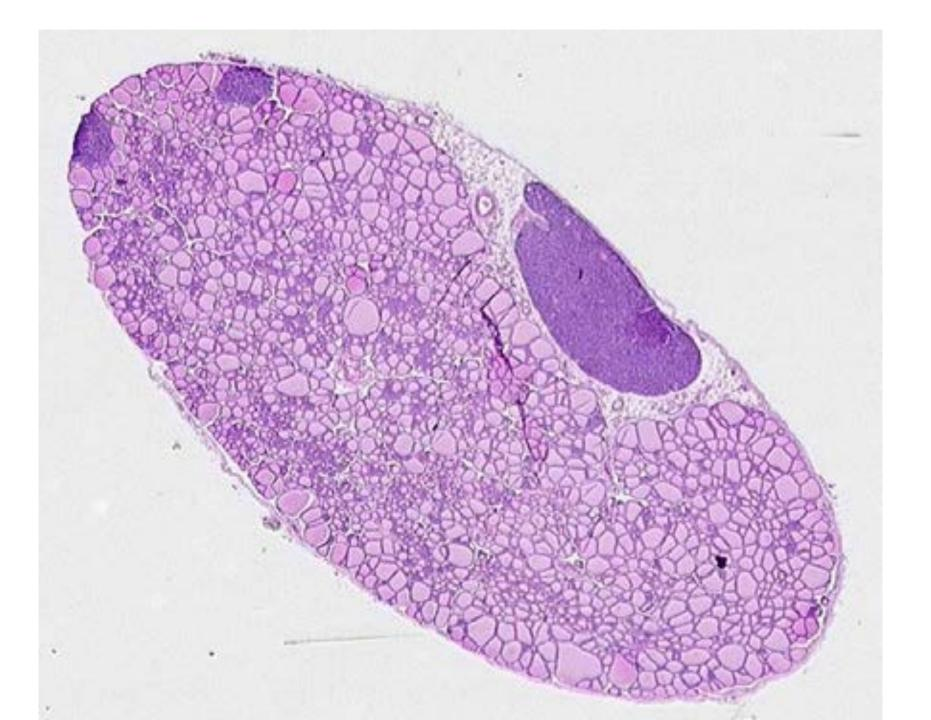

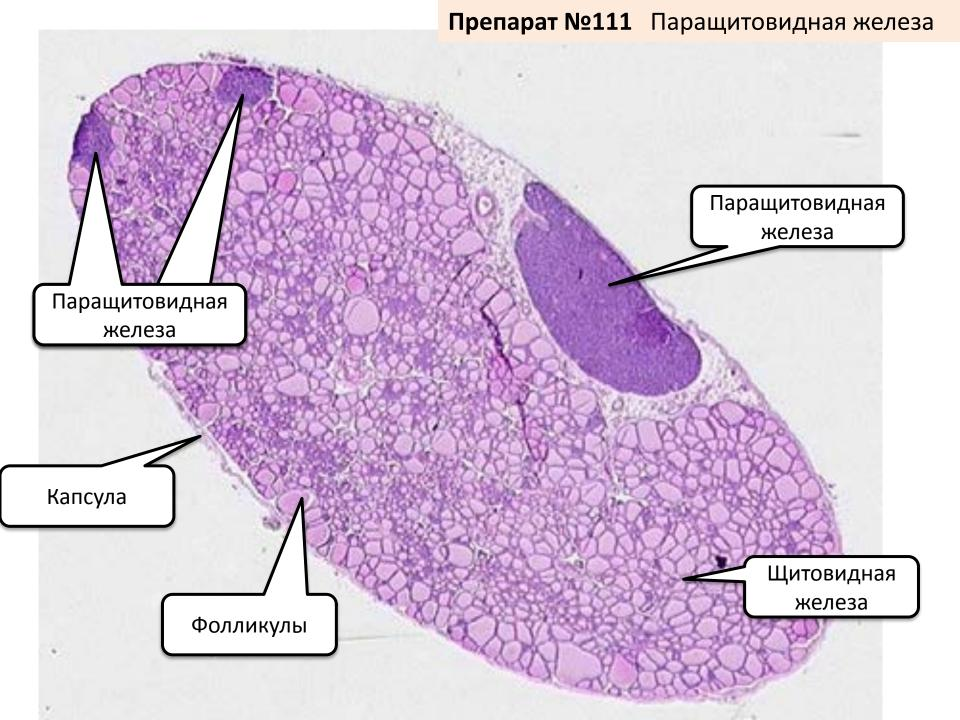

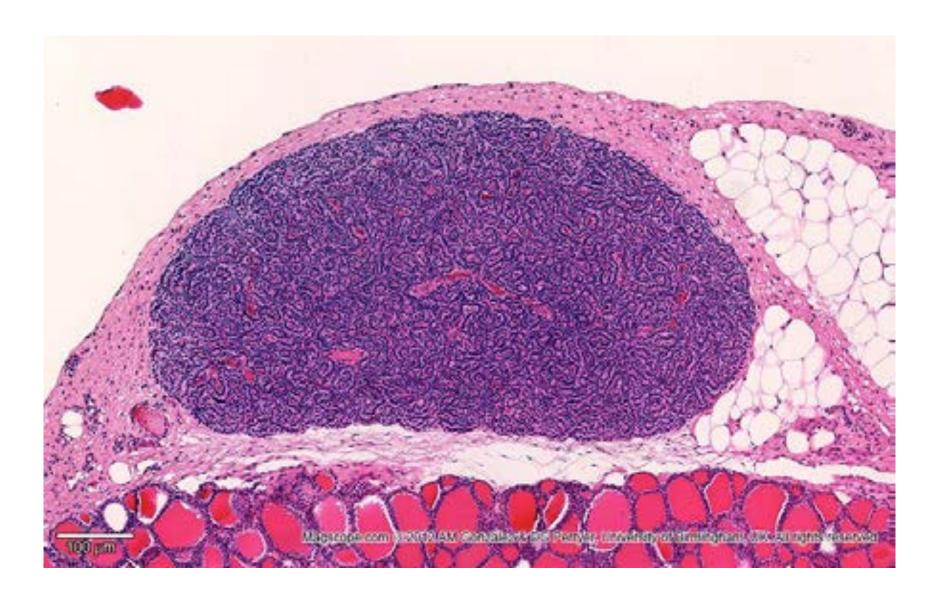

Препарат №111 Паращитовидная железа



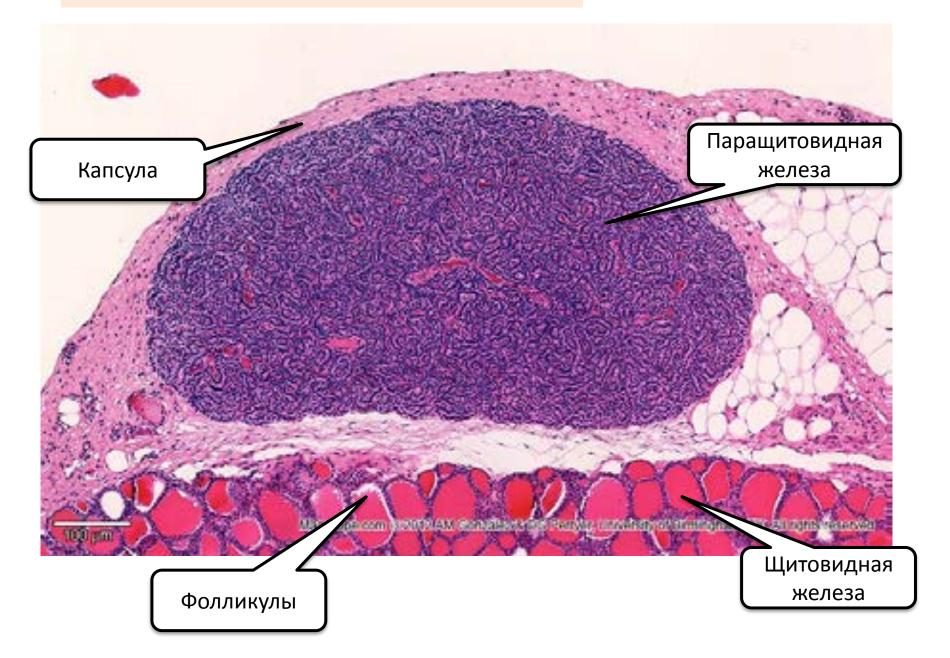

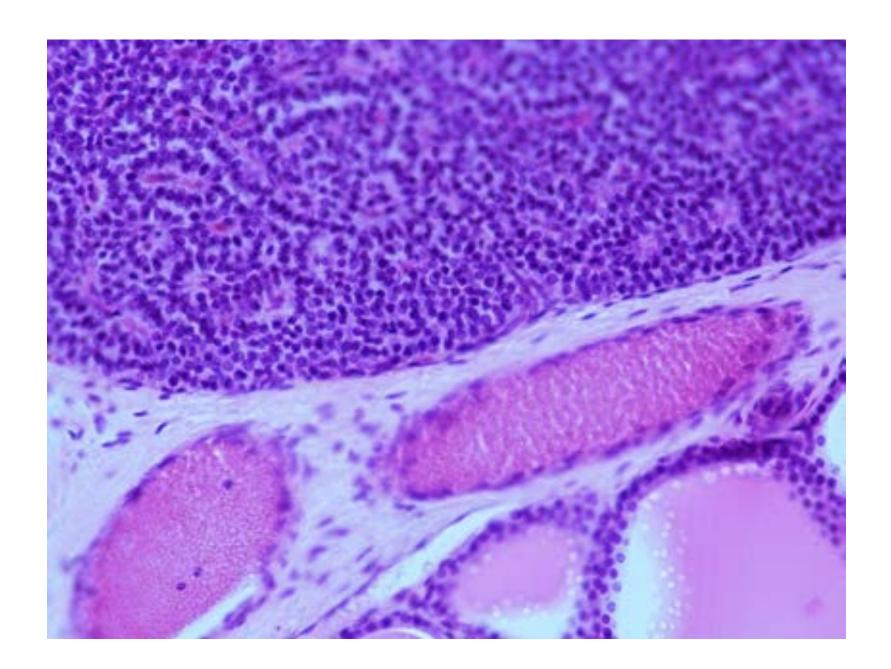

Препарат №111 Паращитовидная железа

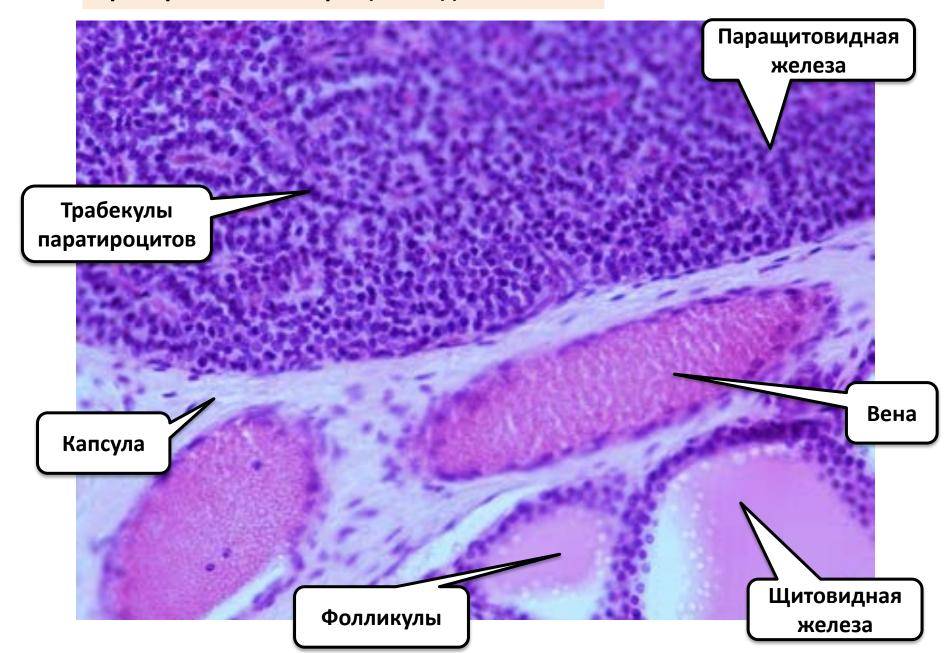

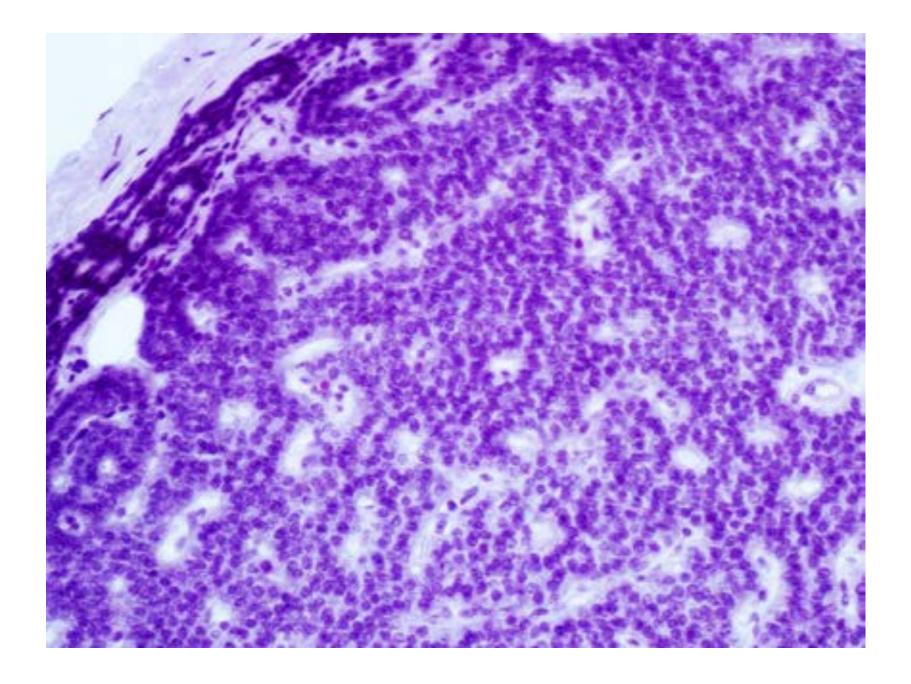

Препарат №111 Паращитовидная железа

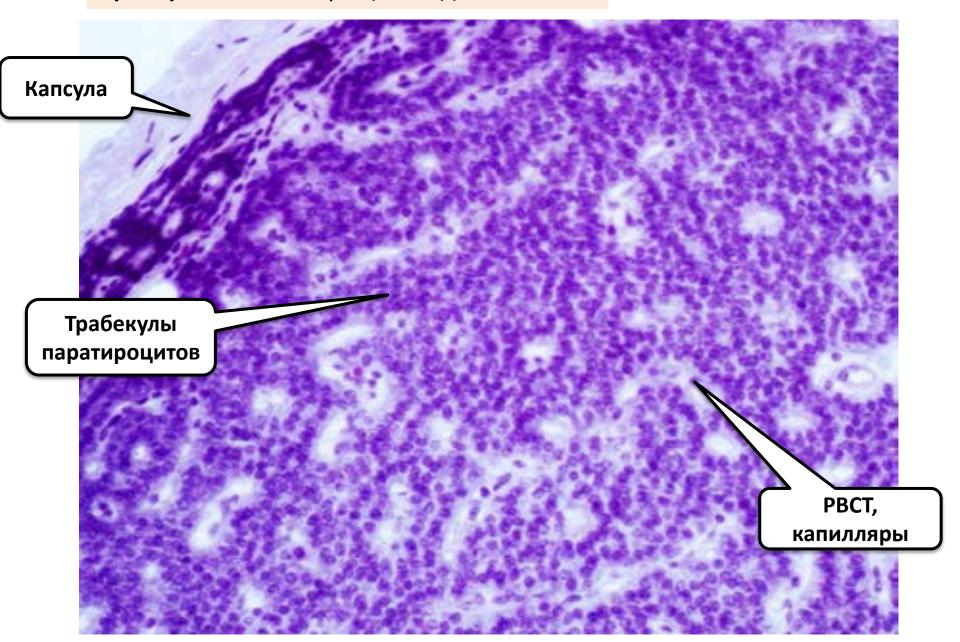

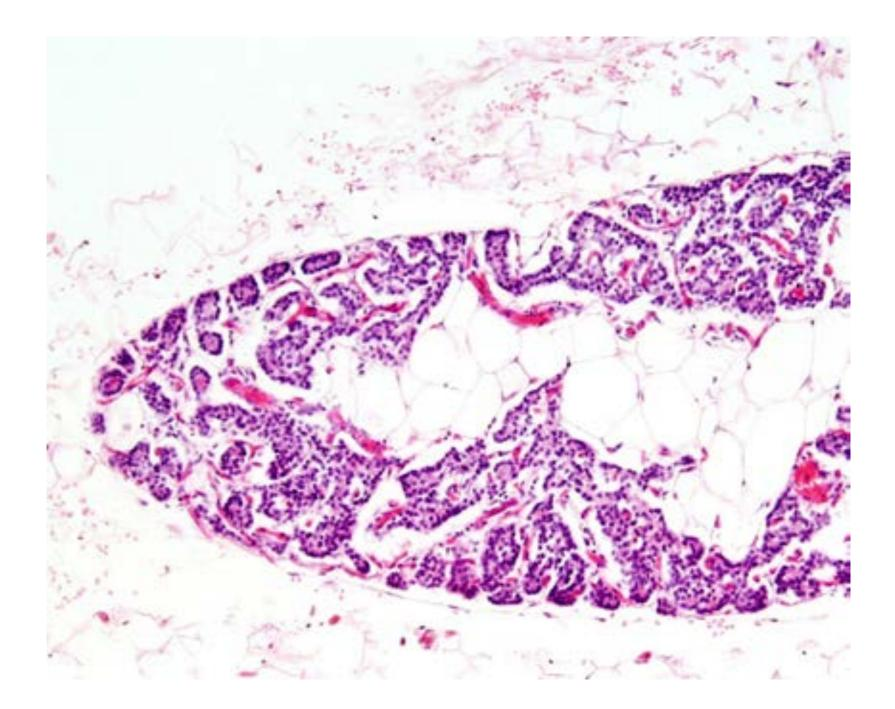

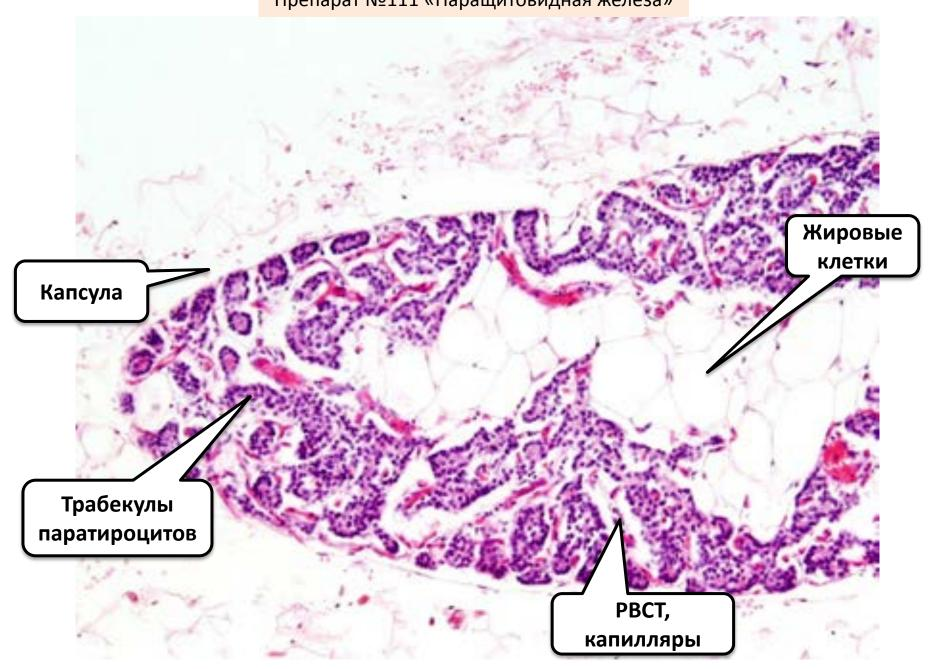

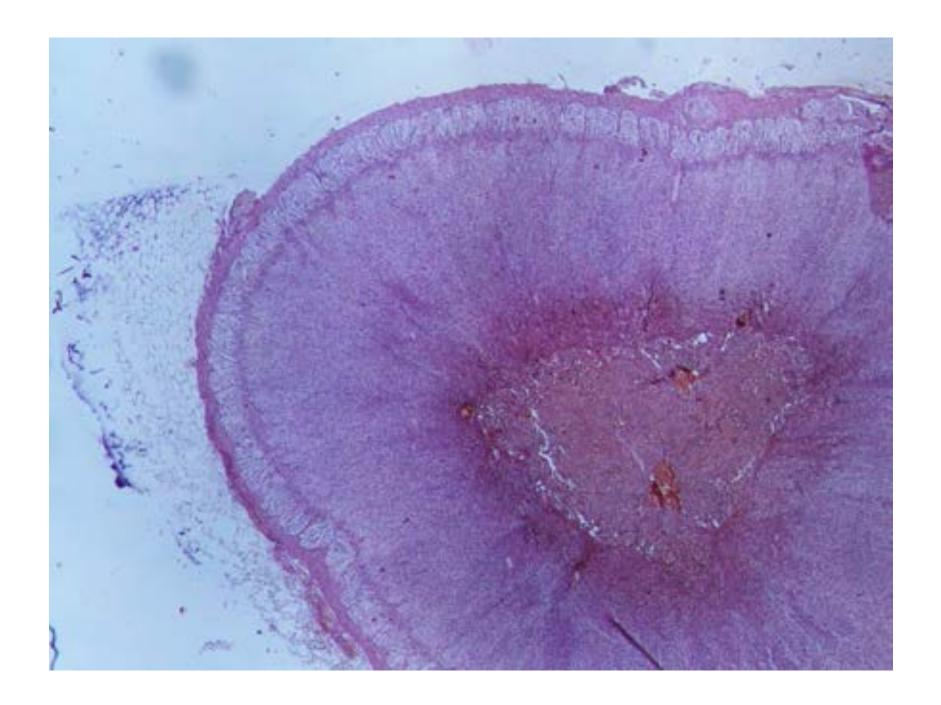

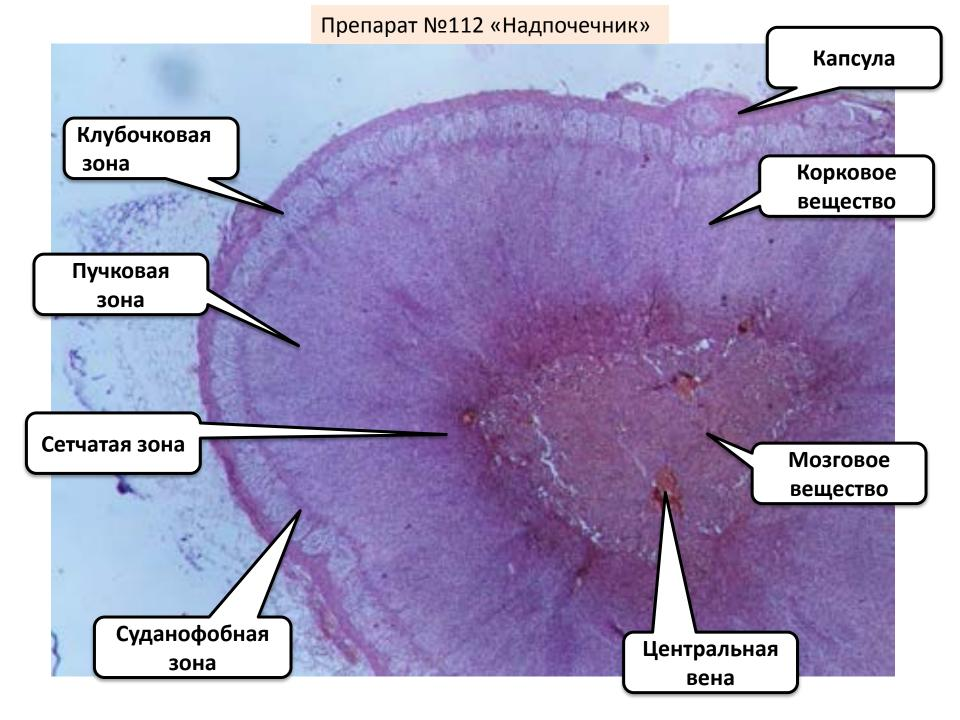

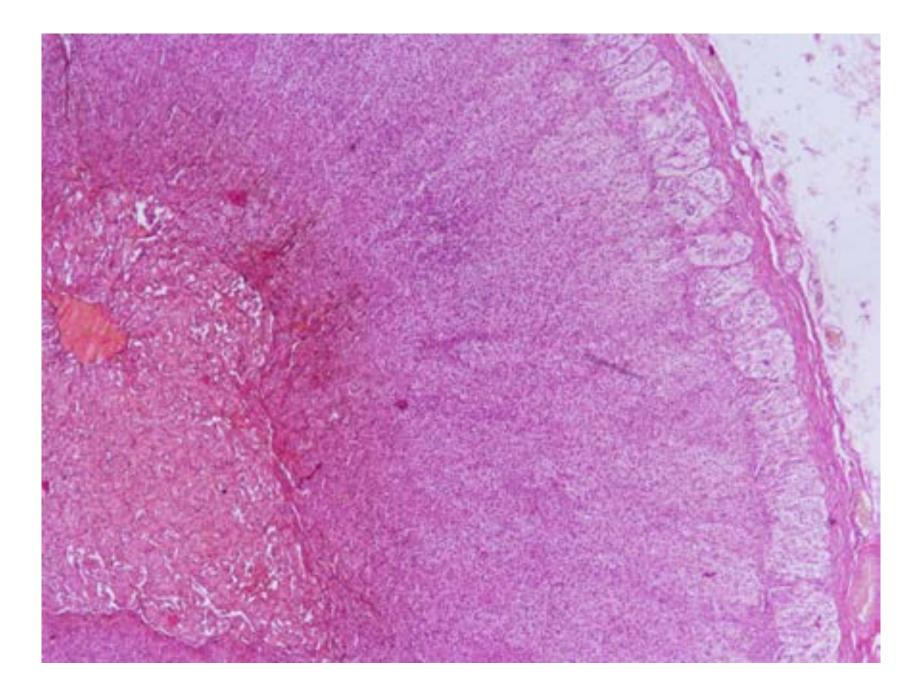

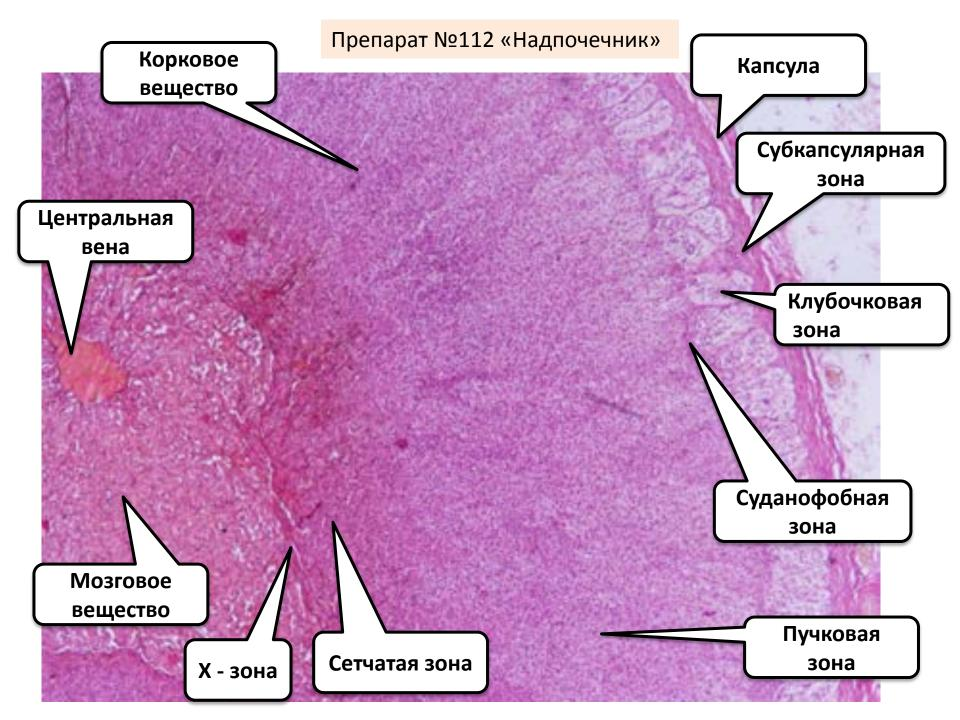

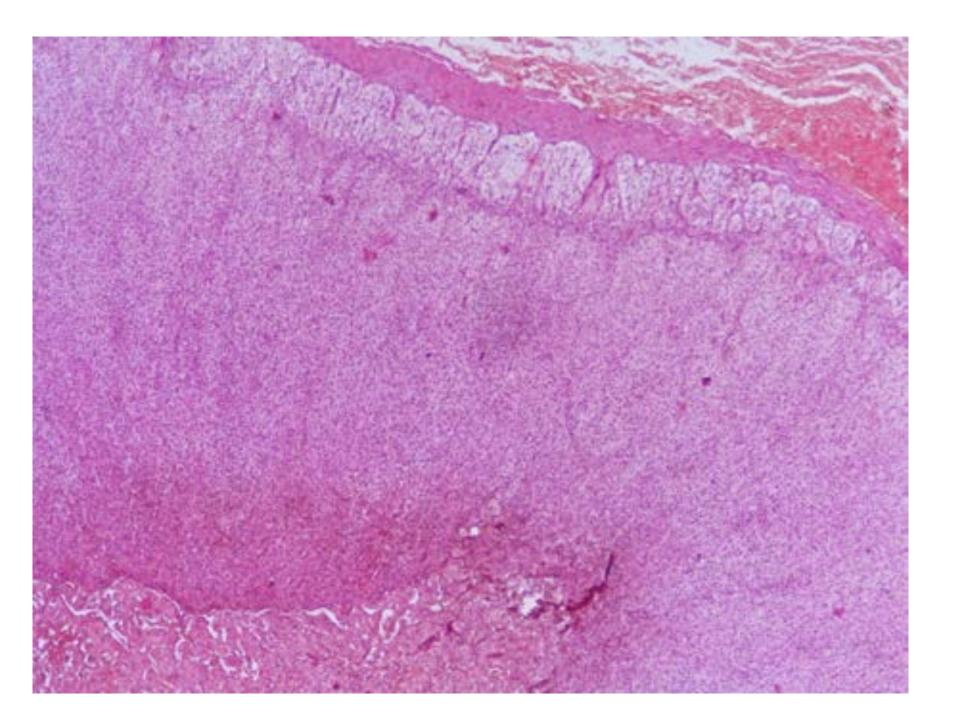

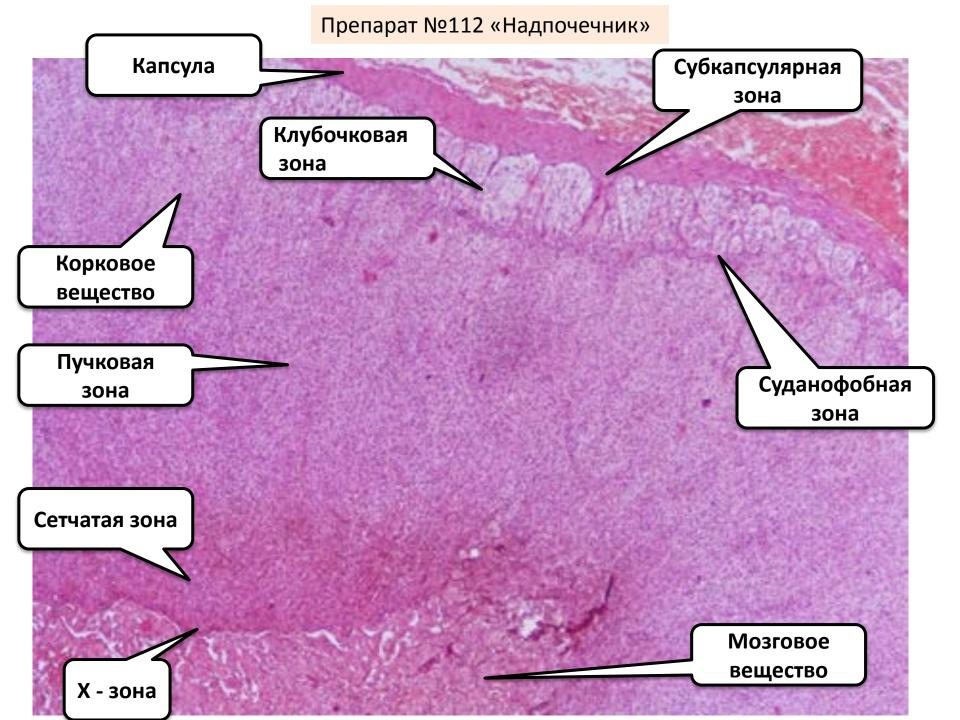

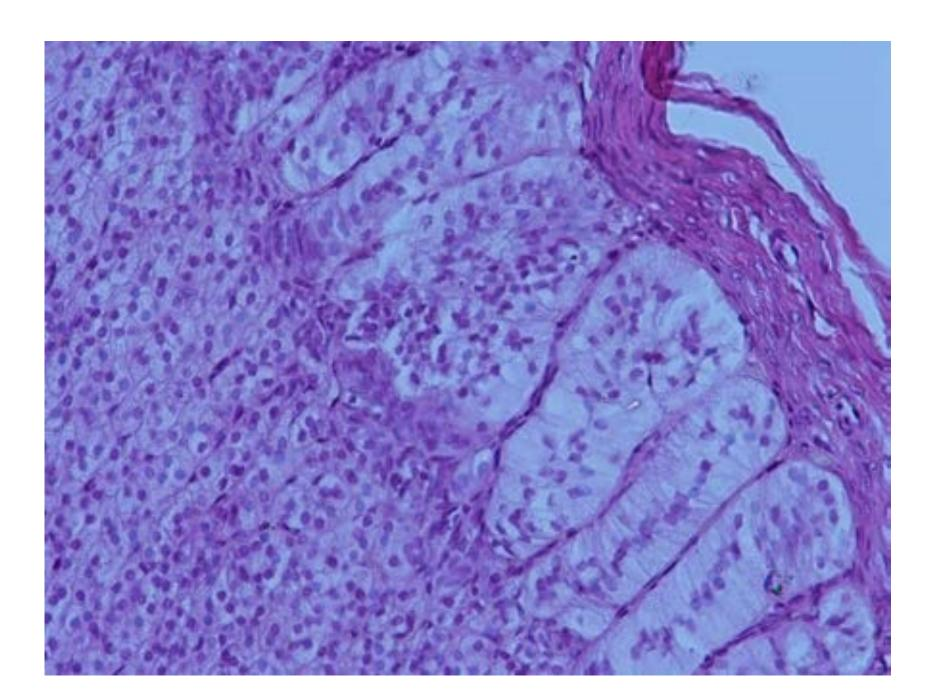

Препарат №112 «Надпочечник»

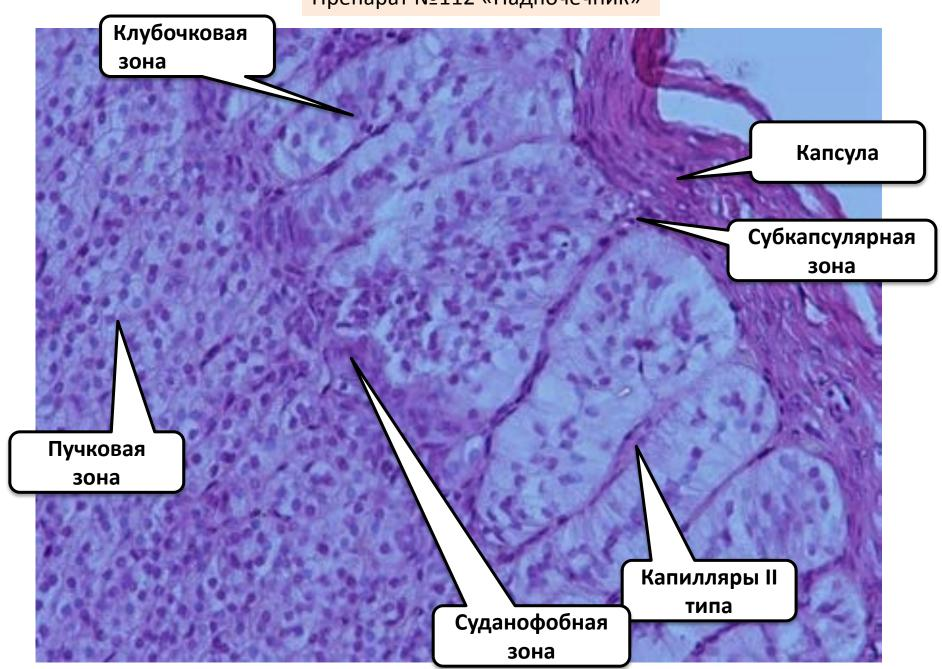

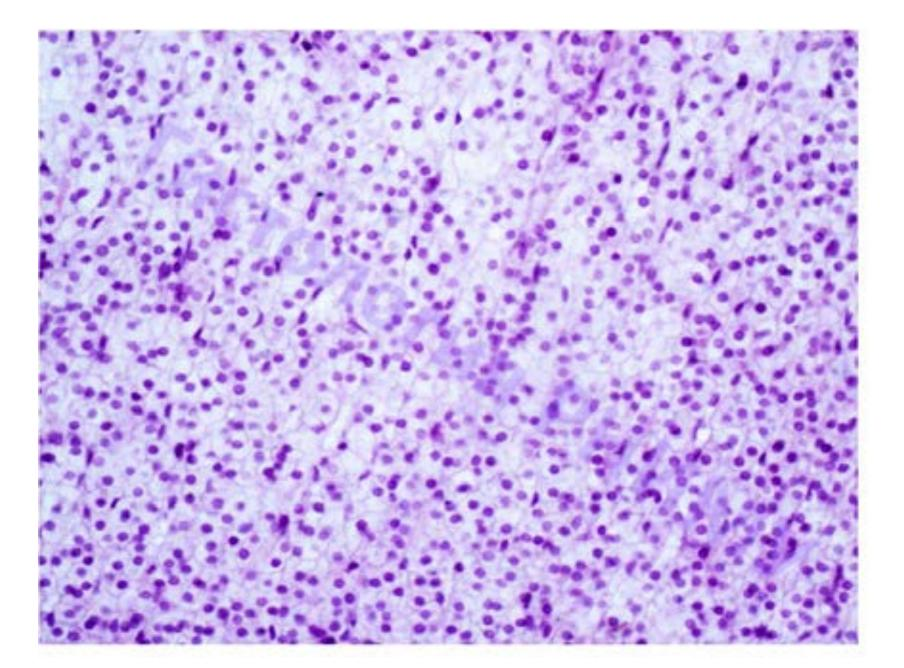

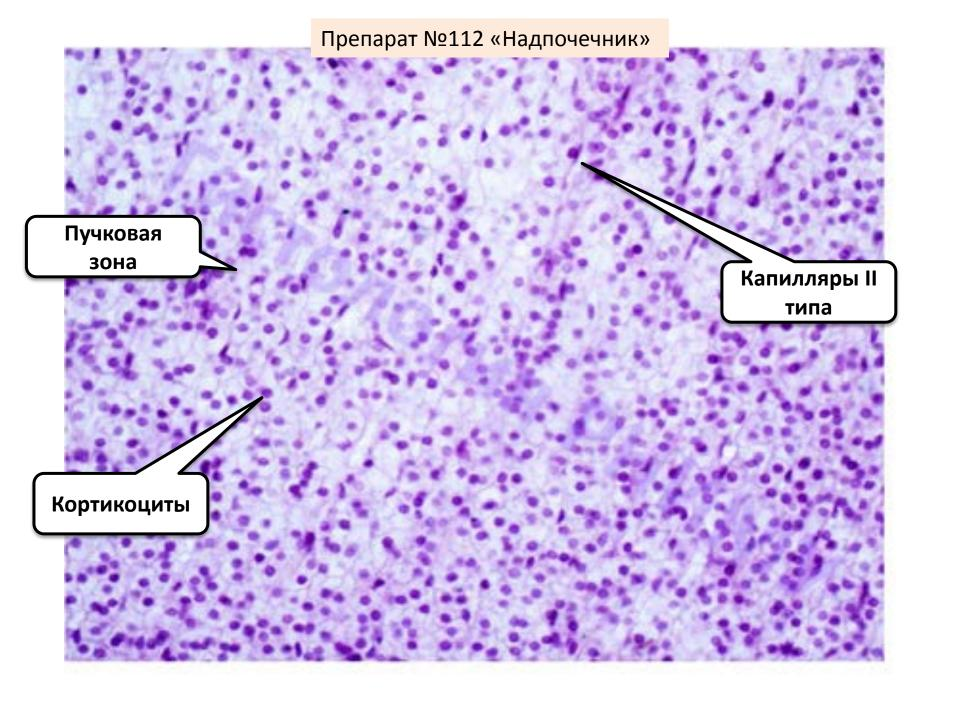

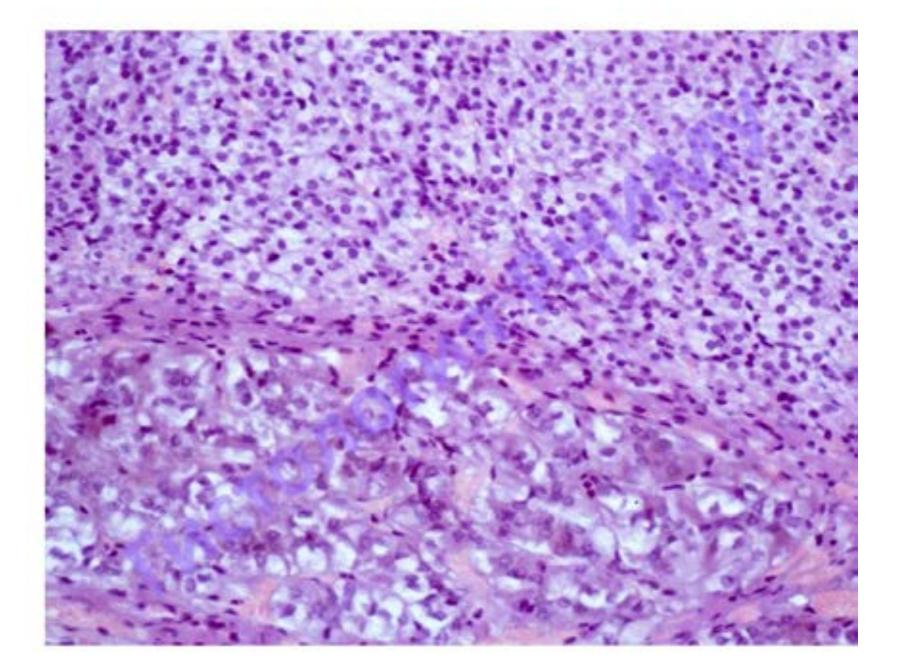

Препарат №112 «Надпочечник»











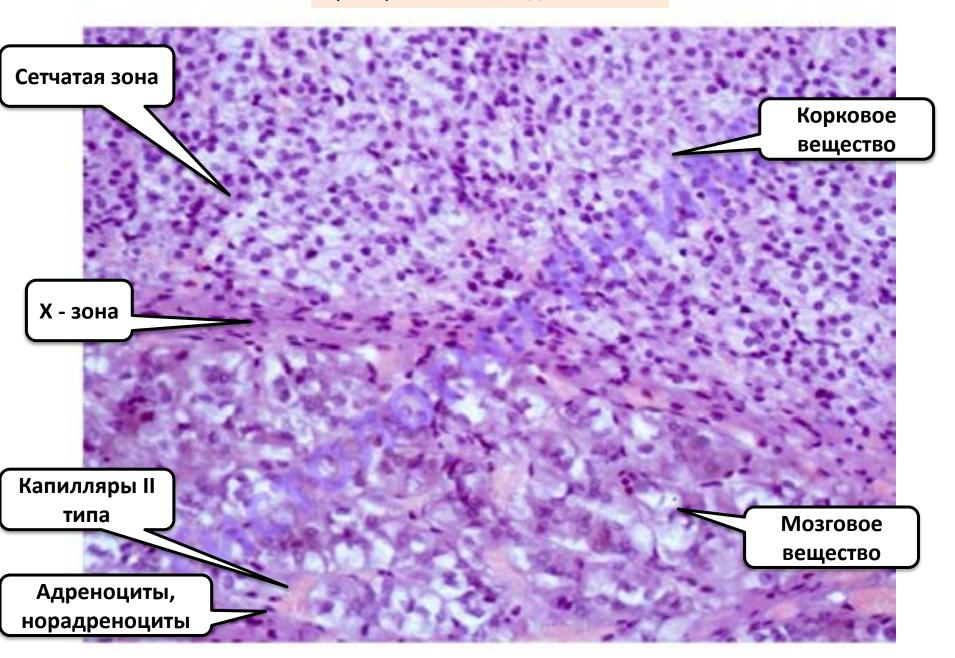

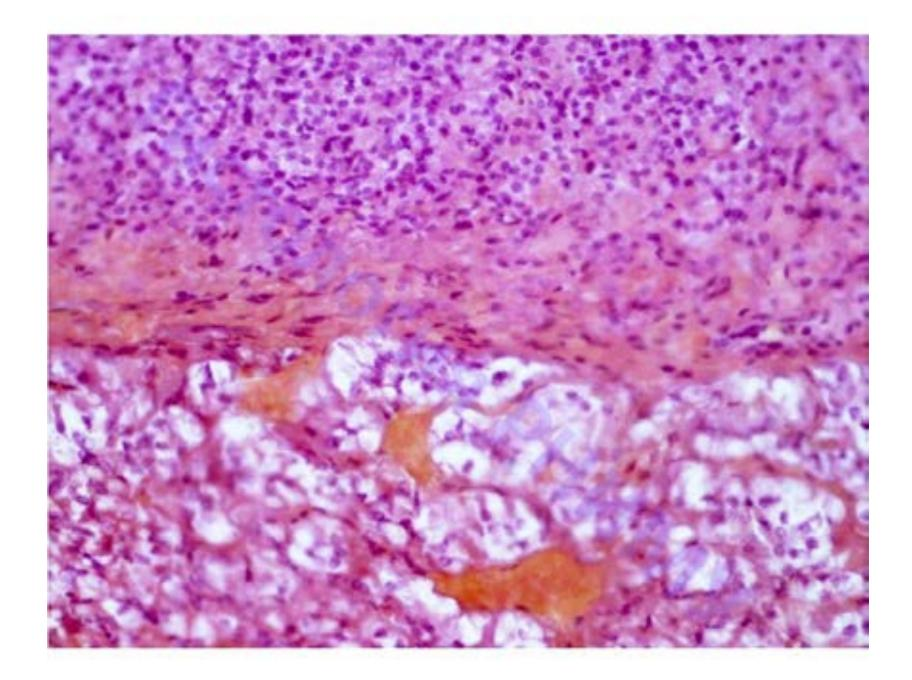

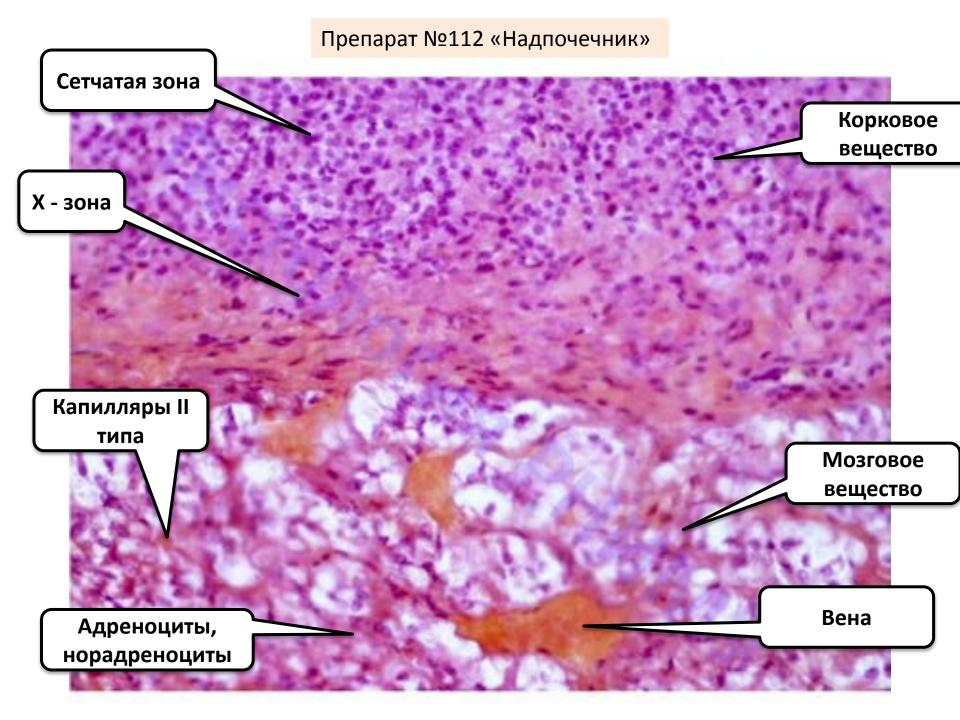

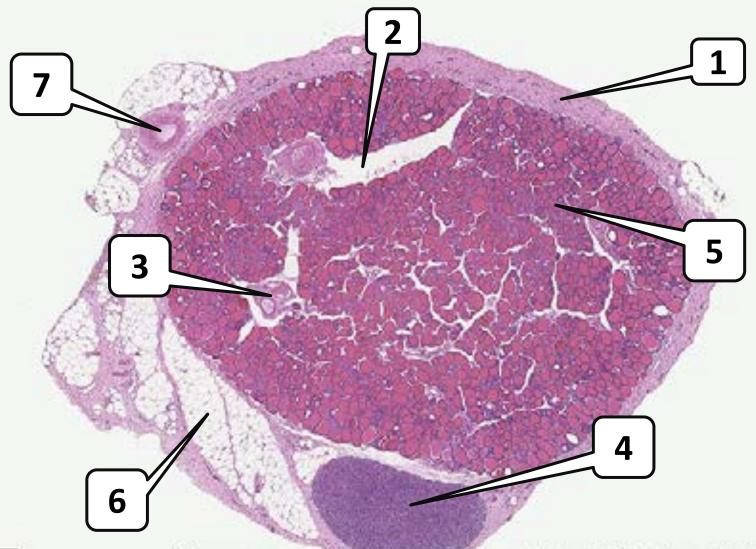

Magscope.com ⊕ 2012 AM Gonzalez & DG Perryer, University of Birmingham, UK. All rights reserv

